

**MODERN**  
**RADIOLOGY**  
eBook

# Vascular Imaging

**ESRF** EUROPEAN SOCIETY  
OF RADIOLOGY



# / Preface

*Modern Radiology* is a free educational resource for radiology published online by the European Society of Radiology (ESR). The title of this second, rebranded version reflects the novel didactic concept of the *ESR eBook* with its unique blend of text, images, and schematics in the form of succinct pages, supplemented by clinical imaging cases, Q&A sections and hyperlinks allowing to switch quickly between the different sections of organ-based and more technical chapters, summaries and references.

Its chapters are based on the contributions of over 100 recognised European experts, referring to both general technical and organ-based clinical imaging topics. The new graphical look showing Asklepios with fashionable glasses, symbolises the combination of classical medical teaching with contemporary style education.

Although the initial version of the *ESR eBook* was created to provide basic knowledge for medical students and teachers of undergraduate courses, it has gradually expanded its scope to include more advanced knowledge for readers who wish to 'dig deeper'. As a result, *Modern*

*Radiology* covers also topics of the postgraduate levels of the *European Training Curriculum for Radiology*, thus addressing postgraduate educational needs of residents. In addition, it reflects feedback from medical professionals worldwide who wish to update their knowledge in specific areas of medical imaging and who have already appreciated the depth and clarity of the *ESR eBook* across the basic and more advanced educational levels.

I would like to express my heartfelt thanks to all authors who contributed their time and expertise to this voluntary, non-profit endeavour as well as Carlo Catalano, Andrea Laghi and András Palkó, who had the initial idea to create an *ESR eBook*, and - finally - to the ESR Office for their technical and administrative support.

*Modern Radiology* embodies a collaborative spirit and unwavering commitment to this fascinating medical discipline which is indispensable for modern patient care. I hope that this *educational* tool may encourage curiosity and critical thinking, contributing to the appreciation of the art and science of radiology across Europe and beyond.

**Minerva Becker, Editor**

Professor of Radiology, University of Geneva, Switzerland

## / Vascular Imaging

### CHAPTER OUTLINE:

Introduction

Vascular Imaging Techniques

Arterial Disease

Venous Disease

Vascular Tumours and Malformations

Take-Home Messages

References

Test Your Knowledge

# / Copyright and Terms of Use

This work is licensed under a [Creative Commons Attribution-NonCommercial-NoDerivatives 4.0 International License](#).

## You are free to:

Share, copy and redistribute the material in any medium or format

## Under the following terms:

/ **ATTRIBUTION** – You must give appropriate credit, provide a link to the license, and indicate if changes were made. You may do so in any reasonable manner, but not in any way that suggests the licensor endorses you or your use.

/ **NONCOMMERCIAL** – You may not use the material for commercial purposes.

/ **NODERIVATIVES** – If you remix, transform, or build upon the material, you may not distribute the modified material.

## How to cite this work:

European Society of Radiology,  
Danilo Alves, Nauris Zdanovskis,  
Paulo Donato, and Minerva Becker (2025)  
ESR Modern Radiology eBook:

/ **Vascular Imaging**.  
DOI 10.26044/esr-modern-radiology-14

## / **Vascular Imaging**

### CHAPTER OUTLINE:

Introduction

Vascular Imaging Techniques

Arterial Disease

Venous Disease

Vascular Tumours and Malformations

Take-Home Messages

References

Test Your Knowledge

# / Signage

**<=> CORE KNOWLEDGE**

**<!> ATTENTION**

**<↑> HYPERLINKS**

**>=< FURTHER KNOWLEDGE**

**>|< COMPARE**

**<∞> REFERENCES**

**<?> QUESTIONS**

## / Vascular Imaging

### CHAPTER OUTLINE:

Introduction

Vascular Imaging Techniques

Arterial Disease

Venous Disease

Vascular Tumours and Malformations

Take-Home Messages

References

Test Your Knowledge

# Vascular Imaging

## AUTHORS

Danilo Alves<sup>1</sup> | Nauris Zdanovskis<sup>2,3</sup> | Paulo Donato<sup>1,4</sup> | Minerva Becker<sup>5,6</sup>

## AFFILIATION

- <sup>1)</sup> Department of Radiology, Coimbra University Hospital, Coimbra, Portugal
- <sup>2)</sup> Department of Radiology, Riga Stradiņš University, Riga, Latvia
- <sup>3)</sup> Department of Radiology, Riga East University Hospital, Riga, Latvia
- <sup>4)</sup> Faculty of Medicine, Coimbra University, Coimbra, Portugal
- <sup>5)</sup> Division of Radiology, Diagnostic Department, Geneva University Hospitals
- <sup>6)</sup> Faculty of Medicine, Geneva University, Geneva, Switzerland

<↑> HYPERLINK

[danioloalves.93@gmail.com](mailto:danioloalves.93@gmail.com)  
[Nauris.Zdanovskis@rsu.lv](mailto:Nauris.Zdanovskis@rsu.lv)  
[pdonato@fmed.uc.pt](mailto:pdonato@fmed.uc.pt)  
[Minerva.Beacker@hug.ch](mailto:Minerva.Beacker@hug.ch)

## CHAPTER OUTLINE:

- Introduction
- Vascular Imaging Techniques
- Arterial Disease
- Venous Disease
- Vascular Tumours and Malformations
- Take-Home Messages
- References
- Test Your Knowledge

# / Chapter Outline

## / Introduction

## / Vascular Imaging Techniques

- / Ultrasound (US)
- / Doppler-US
- / Digital Subtraction Angiography (DSA)
- / Computed Tomography Angiography (CTA)
- / Magnetic Resonance Angiography (MRA)
- / PET CT

## / Arterial Disease

- / Atherosclerosis
- / Pulmonary Embolism
- / Dissection
- / Aneurysm
- / Vasculitis
- / Fibromuscular Dysplasia (FMD)
- / Arterial Compression Syndromes

## / Venous Disease

- / Deep Vein Thrombosis
- / Portal Hypertension
- / Budd Chiari
- / May Thurner Syndrome

## / Vascular Tumours and Malformations

- / Definitions and Classification
- / Benign Vascular Tumours
- / Locally Aggressive or Borderline Tumours
- / Malignant Vascular Tumours
- / Vascular Malformations

## / Take-Home Messages

## / References

## / Test Your Knowledge

# / Vascular Imaging

## CHAPTER OUTLINE:

- Introduction
- Vascular Imaging Techniques
- Arterial Disease
- Venous Disease
- Vascular Tumours and Malformations
- Take-Home Messages
- References
- Test Your Knowledge

## / **Vascular Imaging**

### **CHAPTER OUTLINE:**

#### **Introduction**

Vascular Imaging Techniques

Arterial Disease

Venous Disease

Vascular Tumours and Malformations

Take-Home Messages

References

Test Your Knowledge

# / **Introduction**

# / Introduction

Advances made over the last decade in vascular imaging have enabled us to uncover some of the underlying mechanisms of vascular diseases. Many efforts have been made to establish the evaluation of atherosclerotic plaque progression and vascular inflammatory changes in addition to other biomarkers and clinical manifestations.

Non-invasive cross-sectional imaging techniques play a crucial role in the assessment of the varied manifestations of vascular disease and intervention planning.

## <=> REFERENCE

> see respective  
eBook chapters

For general anatomical, histological and physiological information regarding the vascular system, please refer to your knowledge obtained during your studies in previous years.

This chapter addresses basic concepts of vascular imaging and the most relevant pathologies. Some vascular pathologies and their imaging aspects are already included in other e book chapters, e.g., cardiac imaging, small and large bowel imaging, central nervous system imaging, emergency radiology or chest imaging.

## / Vascular Imaging

### CHAPTER OUTLINE:

#### Introduction

Vascular Imaging Techniques

Arterial Disease

Venous Disease

Vascular Tumours and Malformations

Take-Home Messages

References

Test Your Knowledge

# / Vascular Imaging Techniques

## Vascular Imaging

### CHAPTER OUTLINE:

- Introduction
- Vascular Imaging Techniques**
- Arterial Disease
- Venous Disease
- Vascular Tumours and Malformations
- Take-Home Messages
- References
- Test Your Knowledge

# / Ultrasound (US)

Ultrasound (US) is often the initial screening test for the evaluation of the peripheral vascular system and of the vasculature of some visceral organs, e.g., liver and kidneys.



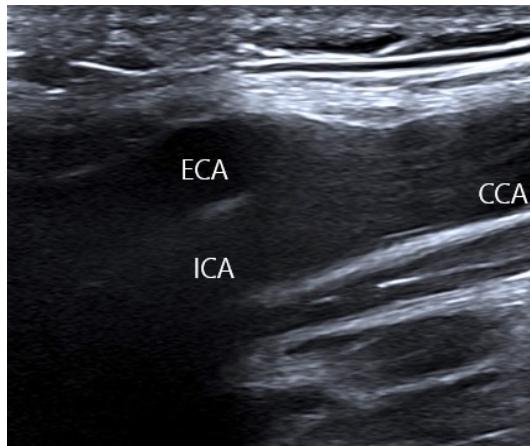

Sagittal grey-scale B-mode US image showing the common carotid artery (CCA) branching into the internal (ICA) and external carotid artery (ECA).



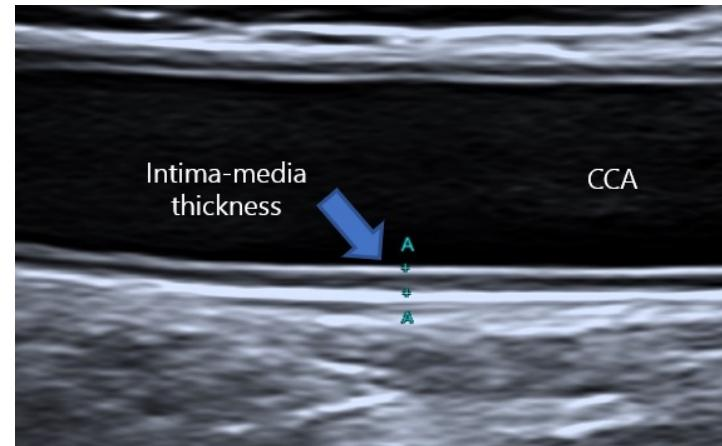

Sagittal grey-scale B mode US showing the left common carotid artery with a normal intima-media complex measuring 0.8 mm (> 1 mm is taken as abnormal).

## / Vascular Imaging

### CHAPTER OUTLINE:

Introduction

#### Vascular Imaging Techniques

/ Ultrasound

Arterial Disease

Venous Disease

Vascular Tumours and Malformations

Take-Home Messages

References

Test Your Knowledge

# / Doppler Ultrasound (Doppler-US)

To evaluate if the stenosis (i.e. due to an atherosclerotic plaque) is hemodynamically significant we employ more complex US modes like **Doppler imaging**.

Doppler imaging includes:

- / **Colour Doppler** – blue (changes colour inside blood vessels depending on flow and speed of blood)
- / **Spectral Doppler** – red (blood flow information is represented in a graph, as a waveform, where the quantitative values can be derived)

Triplex Doppler (M-Mode, Colour Doppler and Spectral Doppler) of the internal carotid artery (ICA) (A) and of the external carotid artery (ECA) (B). The ICA (A) demonstrates a low-resistance pattern with robust diastolic flow (arrows) because it is supplying the brain (which needs constant blood flow). The ECA (B) demonstrates a high-resistance waveform and a low diastolic flow (arrows).



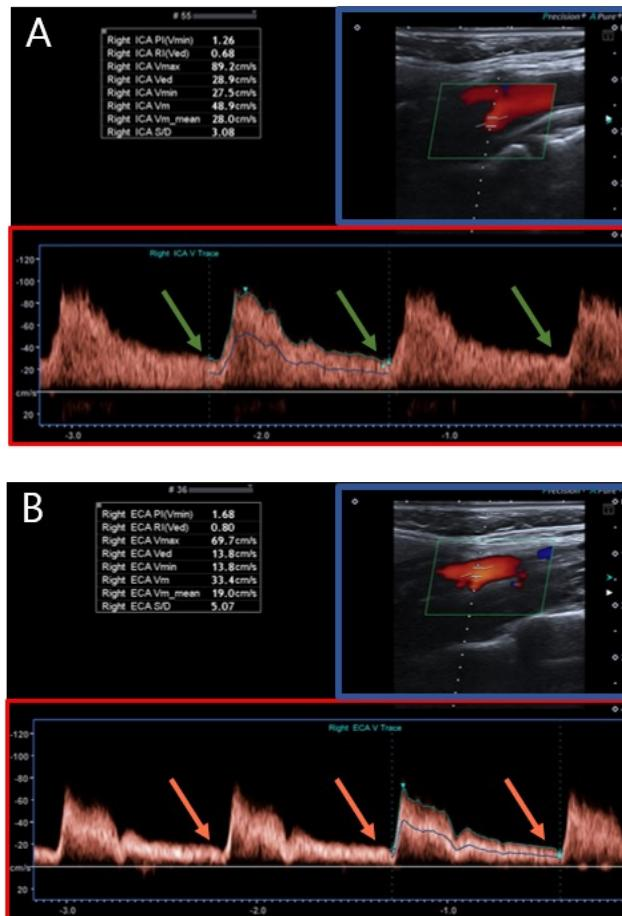

## / **Vascular Imaging**

### CHAPTER OUTLINE:

- Introduction
- Vascular Imaging Techniques**
  - / Doppler Ultrasound
  - Arterial Disease
  - Venous Disease
  - Vascular Tumours and Malformations
  - Take-Home Messages
- References
- Test Your Knowledge

When sound waves hit an object, some of the sound waves are reflected to the sound source. If the reflector is **stationary**, the **reflected sound waves will have the same frequency as the sound waves emitted by the sound source**.

If the reflector is in **motion** - like **red blood cells (RBC)** inside the vessels - the **frequency of the reflected sound waves will differ from the original emitted sound waves (by our probe)**.

This change in frequency is also known as the **Doppler effect**.

This change in frequency is then used to calculate the velocity and the direction of flow.



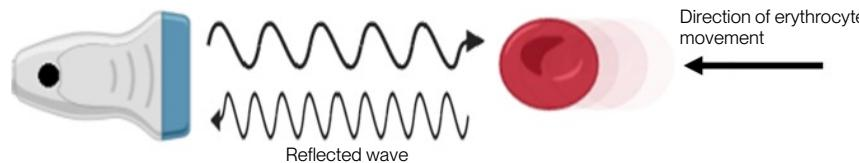

When the RBC are moving towards the probe, the reflected sound waves are compressed, which leads to shortening of the wavelength and thus an increase in frequency.



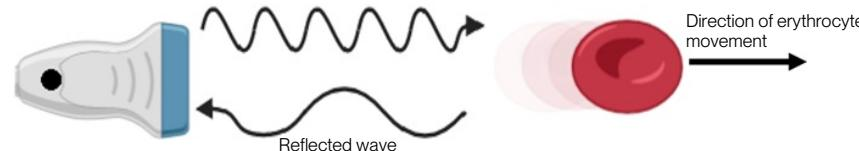

On the contrary, when the RBC are moving away from the probe, the reflected sound waves are stretched out, leading to an increase in wavelength and decreased frequency.

## Vascular Imaging

### CHAPTER OUTLINE:

Introduction

**Vascular Imaging Techniques**

/ Doppler Ultrasound

Arterial Disease

Venous Disease

Vascular Tumours and Malformations

Take-Home Messages

References

Test Your Knowledge

### >< FURTHER KNOWLEDGE

Christian Andreas Doppler (1803-1853) – the Austrian physicist who formulated the principle of the Doppler Effect

This information can be colour coded into a normal ultrasound image. In colour coded Doppler ultrasound, colour type and intensity indicate the direction and speed of the blood flow. By convention:

- / Blood flow running away from the probe is depicted in blue
- / Blood flow running towards the probe is depicted in red

#### **<!> ATTENTION**

If you accidentally rotate the scanner probe by 180 degrees, the colours will switch! And as your probe approaches a 90-angle relative to the vessel, your Doppler signal vanishes altogether!



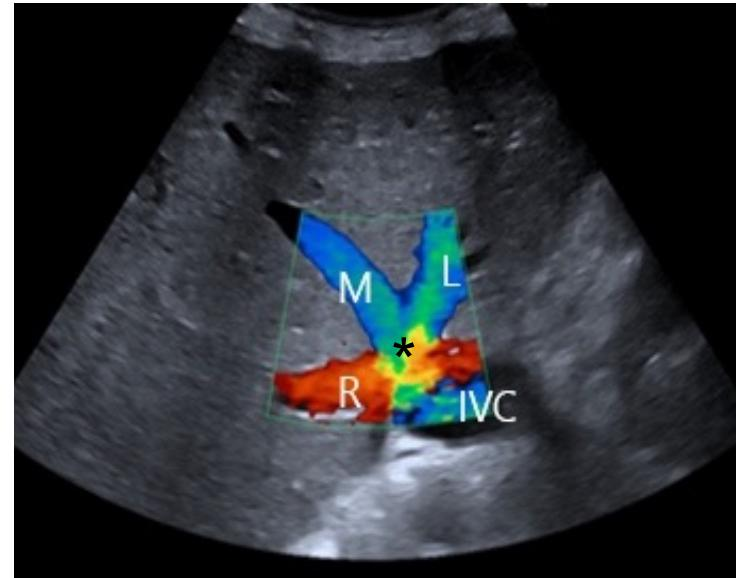

Hepatic vein sonography: Transverse view of the three main hepatic vein trunks (Right – R; Middle – M; Left – L) as they enter the inferior vena cava (IVC).

Blood inside the hepatic veins usually runs towards the IVC and - depending on the position of the probe - flow will go away from the probe (depicted in blue in the left and middle hepatic vein) or towards the probe (depicted in red in the right hepatic vein).

At the level of convergence of the three veins, the blood flow is turbulent – as seen by the area of aliasing effect (\*). Aliasing results in the inability to record the direction and the velocity of blood flow accurately.

## **Vascular Imaging**

### **CHAPTER OUTLINE:**

Introduction

#### **Vascular Imaging Techniques**

/ Doppler Ultrasound

Arterial Disease

Venous Disease

Vascular Tumours and Malformations

Take-Home Messages

References

Test Your Knowledge

Using Spectral Doppler, we can assess the peak systolic velocity (PSV) throughout a vessel of interest.

The table on the right shows the reference PSV values in different vessels.

However, more important than the reference PSV values is the variation of velocities (i.e., when assessing a site for a possible stenosis).

#### ATTENTION

Keep in mind that numerous other reasons can account for discrepancies regarding the measured PSV values. Therefore, the proper examination technique, correct patient positioning and proper interpretation of results should be taken in account!

BLOOD VESSEL	PSV (CM/S)
Abdominal aorta	100-150
Iliac arteries	100-120
Femoral artery	80-110
Popliteal artery	50-80
Internal carotid artery	80 -120
Vertebral artery	25-40
Vena cava	10-45

## Vascular Imaging

### CHAPTER OUTLINE:

Introduction

#### Vascular Imaging Techniques

/ Doppler Ultrasound

Arterial Disease

Venous Disease

Vascular Tumours and Malformations

Take-Home Messages

References

Test Your Knowledge



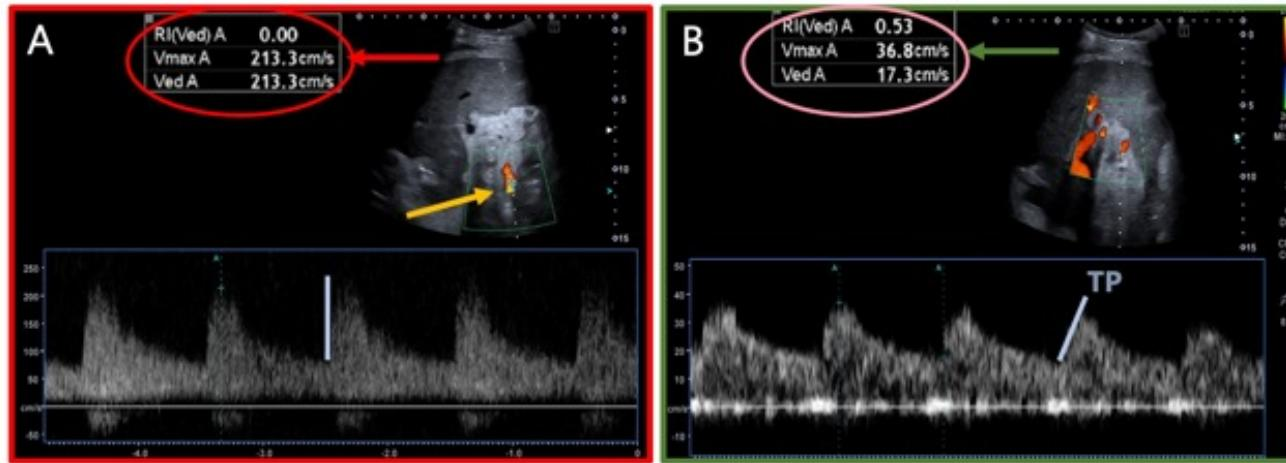

Usually the PSV:

- / Before the stenosis → is slightly higher (yellow).
- / At the site of stenosis  
→ is significantly higher (red).
- / After stenosis  
→ is lower (green).

There are a few other “clues” we use to confirm that a site of stenosis is hemodynamically significant besides the variation in PSV:

The two images below exemplify a Triplex Doppler in a patient with a recent liver transplant:

- / On A, the probe is located just above the stenosis; note the aliasing artifact in a segment of the hepatic artery. Spectral Doppler shows a significant elevation of the PSV (arrow)
- / Downstream of the stenotic segment (B) we have a reduced PSV velocity, with a “Tardus Parvus” (TP) waveform (= prolonged systolic acceleration and small systolic amplitude with rounding of the peak) and a decreased Resistive Index (RI)

RI = (PSV- EDV)/ PSV; EDV = End Diastolic Velocity. The normal RI values vary from one artery to another as they depend on the target organs, which have different flow requirements.

## Vascular Imaging

### CHAPTER OUTLINE:

Introduction

**Vascular Imaging Techniques**

/ Doppler Ultrasound

Arterial Disease

Venous Disease

Vascular Tumours and Malformations

Take-Home Messages

References

Test Your Knowledge

## Indications for DSA (diagnostic and/or treatment):

- / Aneurysms
- / Thrombosis
- / Vascular abnormalities
- / Arteriovenous malformations and/or fistulas
- / Haemorrhage
- / Complications post-transplant
- / Tumours

>|< **COMPARE**

### ADVANTAGES OF DSA:

- + Minimally invasive
- + Can be performed on an outpatient basis
- + Real time observation
- + DSA resolution is superior to the resolution of CTA and MRA
- + Ability to perform concurrent endovascular treatment of many pathologies

### DISADVANTAGES AND COMPLICATIONS OF DSA:

- Exposure to X-rays
- Contrast-related allergic reactions
- Acute kidney Injury (due to contrast media)
- Haematoma, infection, thrombus, pseudoaneurysm at the puncture site
- Vessel dissection (at the puncture site or in a distant location)

## Vascular Imaging

### CHAPTER OUTLINE:

- Introduction
- Vascular Imaging Techniques**
  - / Digital Subtraction Angiography (DSA)
- Arterial Disease
- Venous Disease
- Vascular Tumours and Malformations
- Take-Home Messages
- References
- Test Your Knowledge

# / Digital Subtraction Angiography (DSA)

Digital Subtraction Angiography (DSA) is an imaging technique, where a catheter is inserted into a blood vessel (for arteriography usually the femoral artery) after which contrast material is injected through the catheter under fluoroscopic guidance. Local anaesthesia is administered at the puncture site.

The **goal** is to visualise blood vessels for diagnostic or radiologic interventional procedures.

First, a **mask** (non-contrast image) is obtained. Then, **consecutive images** of the area to be investigated are acquired at a set rate **during** the injection of contrast material. The mask is subtracted from these images to better visualise the filled vessels (by removing the distracting bony structures or other dense structures). The subtracted images can be seen in **real-time**.

After the **DSA**, haemostasis is applied at the puncture site and the immobilised patient is carefully observed during usually 4-6 h.



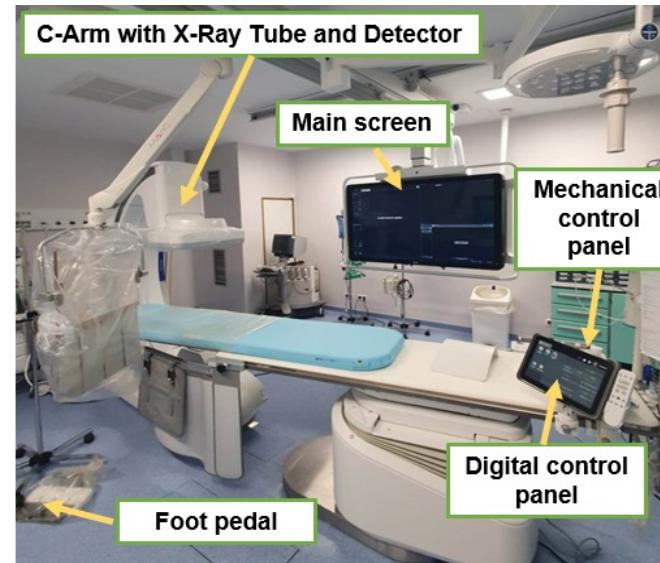

Angio-suite at Coimbra Hospital and University Centre

## Vascular Imaging

### CHAPTER OUTLINE:

Introduction

#### Vascular Imaging Techniques

/ Digital Subtraction Angiography (DSA)

Arterial Disease

Venous Disease

Vascular Tumours and Malformations

Take-Home Messages

References

Test Your Knowledge

Before performing a DSA, several things must be considered:

- / Arterial vs. venous
- / Access site (arm, leg, neck etc.)
- / Access side (right or left)
- / Direction of puncture (antegrade or retrograde)



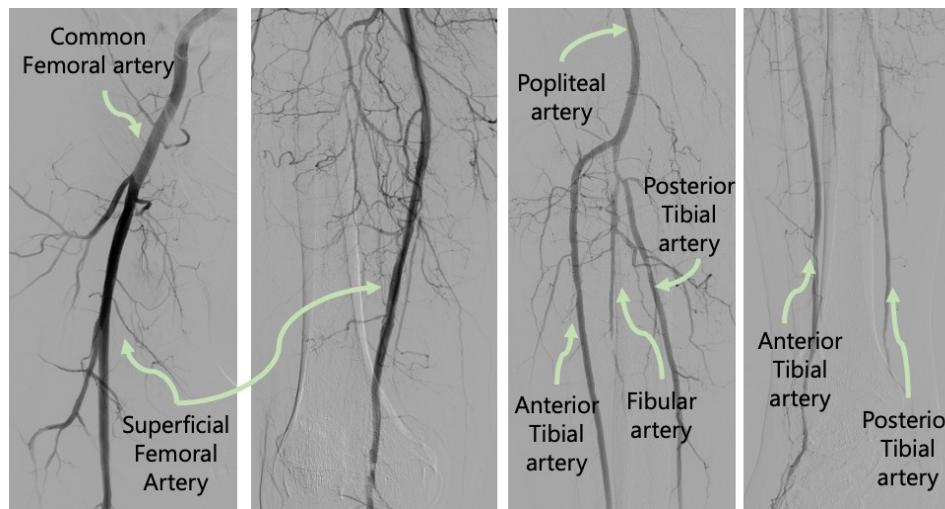

Access choice depends on the procedure whether it is **diagnostic angiography** or **interventional treatment**, and which is the target site (cerebral blood vessels, peripheral blood vessels, visceral blood vessels, etc.).

## Lower Limb Angiography

Femoral artery angiography  
 ↓  
 Distal femoral and popliteal angiography  
 ↓  
 Popliteal and proximal tibial angiography  
 ↓  
 Distal tibial and foot angiography

# Vascular Imaging

## CHAPTER OUTLINE:

Introduction

### Vascular Imaging Techniques

/ Digital Subtraction Angiography (DSA)

Arterial Disease

Venous Disease

Vascular Tumours and Malformations

Take-Home Messages

References

Test Your Knowledge

Endovascular interventional procedures are performed by first getting access to a vessel, usually in the groin (most commonly the femoral artery).

After recanalisation of the stenotic or occluded segment, the artery is **dilated with a balloon** and, if necessary, recanalisation is followed by **stenting**.

Newer developments include **drug-coated balloons** to improve vessel patency and **atherectomy** to debulk calcifications.

#### >< FURTHER KNOWLEDGE

**Sven Ivar Seldinger (1921-1998)**  
- the Swedish interventional radiologist who pioneered the **Seldinger Technique** (= gold standard method for vessel catheterisation)



<https://www.sciencedirect.com/topics/medicine-and-dentistry/seldinger-technique>

Image from: [https://www.jvir.org/article/S1051-0443\(2821\)2901195-7/pdf](https://www.jvir.org/article/S1051-0443(2821)2901195-7/pdf)



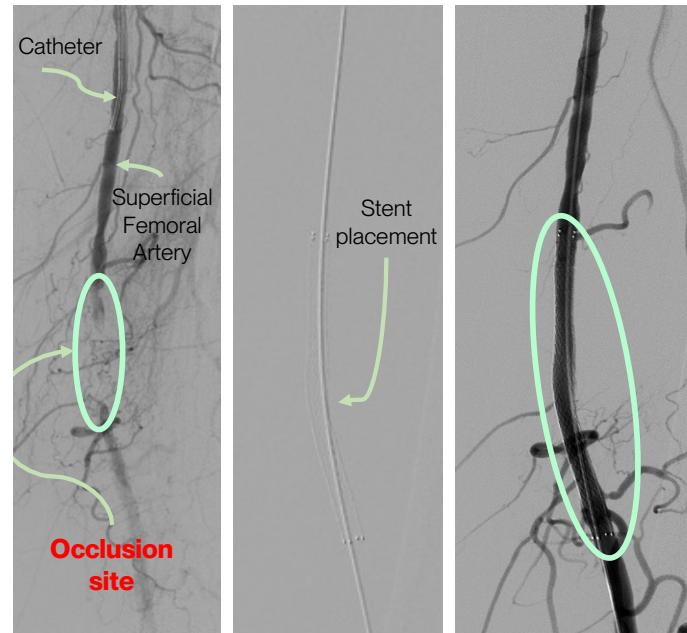

Superficial Femoral Artery Stenosis → Stenting → Post-stenting Result

## Vascular Imaging

### CHAPTER OUTLINE:

Introduction

#### Vascular Imaging Techniques

/ Digital Subtraction Angiography (DSA)

Arterial Disease

Venous Disease

Vascular Tumours and Malformations

Take-Home Messages

References

Test Your Knowledge

## / Visceral Angiography

It's also possible to access visceral organ arteries and perform DSA. To do so it is necessary to insert the catheter in the femoral artery and then "navigate" through the aorta until the catheter is placed in the desired artery and contrast media is injected.

During visceral angiography one may also perform therapeutic interventions, like stenting, embolisation (with coils, «glue» or other materials).

### <?> QUESTION

In this case shown on the left the patient had upper gastrointestinal bleeding treated by the deployment of a "metallic plug".

Can you identify the vessel where the plug was inserted?

> Answer: Gastroduodenal artery (\*)



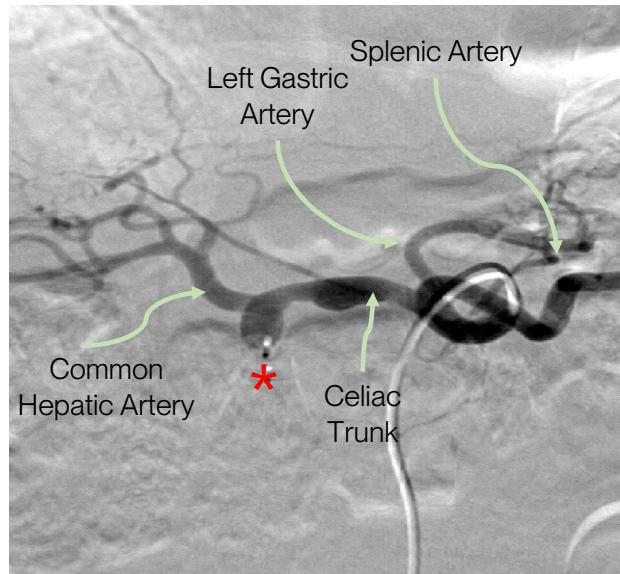

DSA of the celiac trunk and its branches:

- / Common hepatic artery
- / Left gastric artery
- / Splenic artery

### <>> REFERENCE

> see eBook chapter  
Interventional Radiology

## / Vascular Imaging

### CHAPTER OUTLINE:

Introduction

#### Vascular Imaging Techniques

/ Digital Subtraction Angiography (DSA)

Arterial Disease

Venous Disease

Vascular Tumours and Malformations

Take-Home Messages

References

Test Your Knowledge

## Vascular Imaging



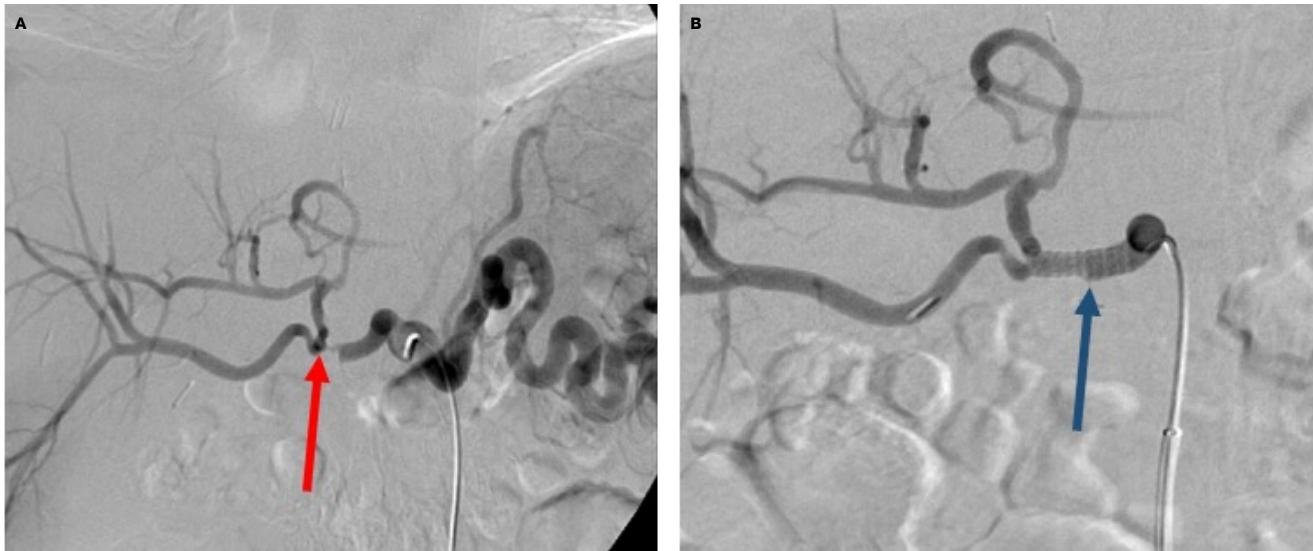

DSA of the celiac trunk showing a stenosis of the proper hepatic artery, right before it branches into the left and right hepatic arteries (A).

On the right you can see an angioplasty of the hepatic artery with stent implantation (B).

### CHAPTER OUTLINE:

Introduction

#### Vascular Imaging Techniques

/ Digital Subtraction Angiography (DSA)

Arterial Disease

Venous Disease

Vascular Tumours and Malformations

Take-Home Messages

References

Test Your Knowledge



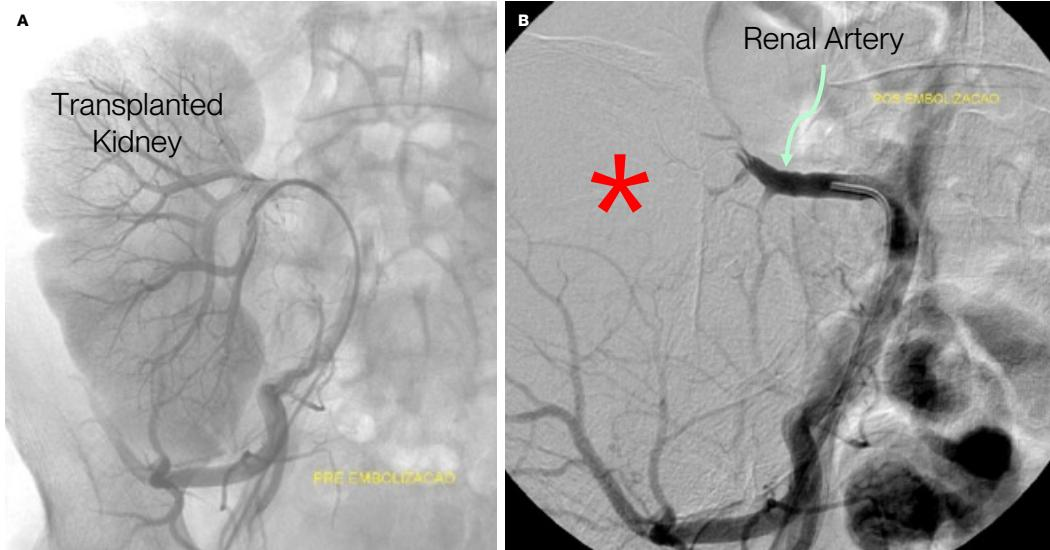

DSA of the renal artery of a non-functioning transplanted kidney (A). On B the kidney is no longer visible (\*) as it was excluded by embolisation of the renal artery (arrow).

## Vascular Imaging

### CHAPTER OUTLINE:

Introduction

#### Vascular Imaging Techniques

/ Digital Subtraction Angiography (DSA)

Arterial Disease

Venous Disease

Vascular Tumours and Malformations

Take-Home Messages

References

Test Your Knowledge

DSA allows not only access to arteries, but we can also access veins!

By performing venography keep in mind in which direction the blood flows.

For lower limb and pelvic venography, access is gained through the popliteal vein.

It is also possible to perform interventions, like balloon dilatation, stent implantation, venous filter placement or embolisation.

On the images on the right, we have an example of a left varicocele embolisation via the right femoral vein with coiling of the left testicular vein.

#### !=> ATTENTION

Isolated right sided varicoceles should be further evaluated for the presence of retroperitoneal disease (e.g., renal cancer) as the right testicular vein drains directly into the inferior vena cava (IVC)!



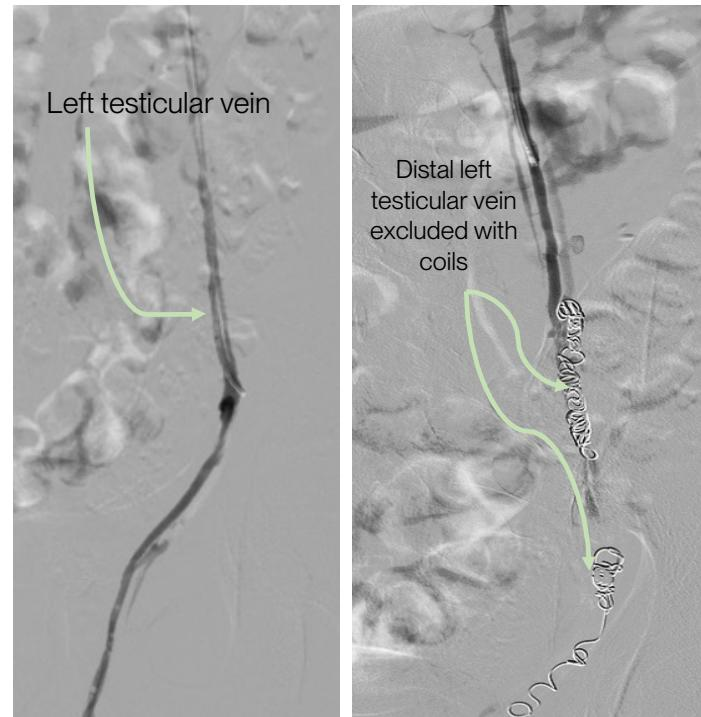

Access route: Right femoral vein > Inferior vena cava > Left renal vein > Left testicular vein embolisation (coiling)

## Vascular Imaging

### CHAPTER OUTLINE:

Introduction

#### Vascular Imaging Techniques

/ Digital Subtraction Angiography (DSA)

Arterial Disease

Venous Disease

Vascular Tumours and Malformations

Take-Home Messages

References

Test Your Knowledge

# / Computed Tomography Angiography (CTA)

Computed tomography (CT) angiography (CTA) is a powerful CT scanning technique used for the visualisation of **arteries and veins** (CT venography, CTV) following intravenous contrast injection. It is routinely used for the assessment of the cerebral and neck vessels, chest vessels, coronary arteries, splanchnic, pelvic and peripheral vessels. CTA is a cost-effective, widely available technique, which is less invasive than DSA.

## >< FURTHER KNOWLEDGE

The actual procedure depends on **institutional protocols and guidelines**, as well as on the **area to be examined**. Nevertheless, the following applies for all different CTA examinations:

- / The patient is in the supine position
- / Iodinated contrast material is injected in an antecubital vein; the injection rate is about 4-5 ml/s for arterial imaging
- / ECG gating can be used in some instances (coronary and chest CTA)
- / Arterial phase images are obtained either by monitoring arrival of contrast bolus in the region of interest (bolus tracking) or by administering a test bolus to calculate the optimal scan delay; alternatively pre-defined scan intervals can be used (especially for splanchnic CTA)
- / In addition to the axial acquired images, two-dimensional (2D) multiplanar reconstructions (MPR), Maximum Intensity Projections (MIP) and volume rendering (VR) or surface shaded displays (SSD) are used for data analysis

CTA with 3D SSD reconstruction of the entire aorta with the ascending aorta (ascA), aortic arch (AA), subclavian artery (SA), abdominal aorta (AbdA), renal arteries (RA), common iliac arteries (CIA), internal iliac arteries (IIA), external iliac arteries (EIA).



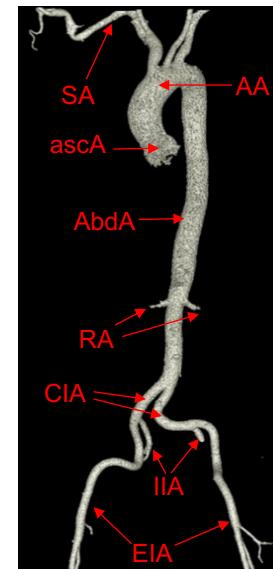

## / Vascular Imaging

### CHAPTER OUTLINE:

Introduction

### Vascular Imaging Techniques

/ Computed Tomography Angiography (CTA)

Arterial Disease

Venous Disease

Vascular Tumours and Malformations

Take-Home Messages

References

Test Your Knowledge

## Vascular Imaging

### CHAPTER OUTLINE:

Introduction

#### Vascular Imaging Techniques

/ Computed Tomography Angiography (CTA)

Arterial Disease

Venous Disease

Vascular Tumours and Malformations

Take-Home Messages

References

Test Your Knowledge

Different types of CTA reconstructions can be obtained from the same contrast-enhanced CT acquisition. In this figure, reconstructions of the polygon of Willis (green circle, A-C) and of the right carotid bifurcation (blue arrow, D-F) are shown. Both the polygon and the carotid arteries are normal.

The goal in this CTA examination is to achieve maximum contrast enhancement in the arteries with minimal or no enhancement in the venous system.

A and D: axial contrast enhanced CT images obtained in the arterial phase (0.75 mm slice thickness).

Axial (B) and sagittal (E) MIP

3D VR view of the polygon of Willis (green circle) seen from above (C) and lateral view of the right carotid bifurcation (blue arrow, F).

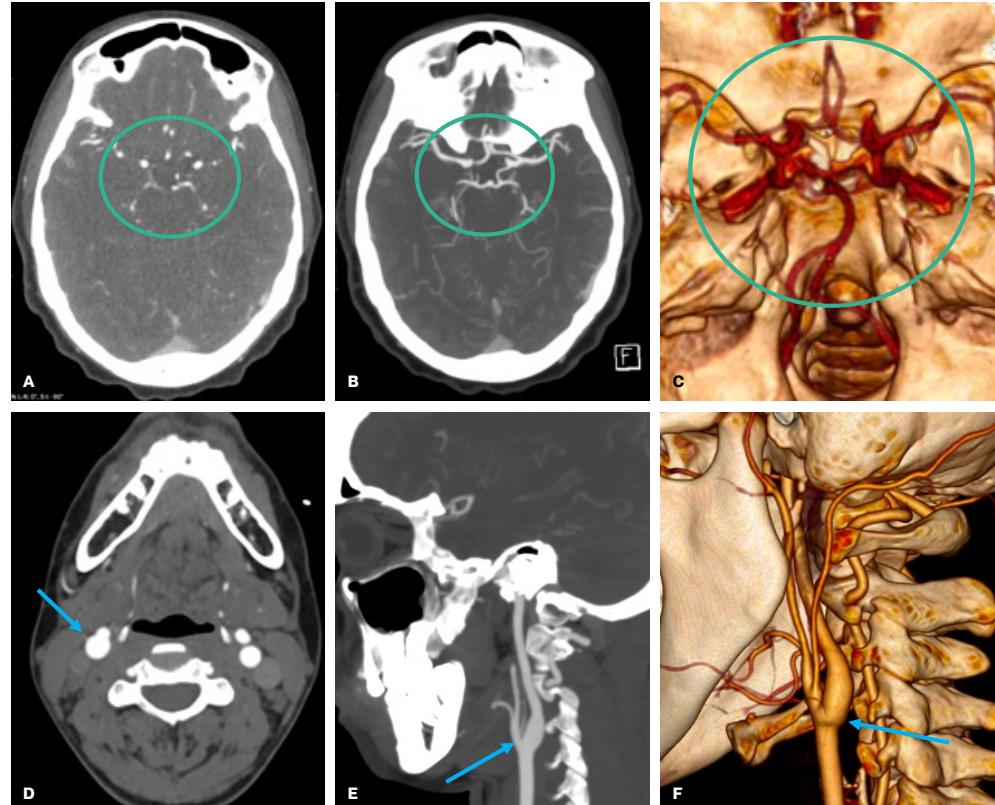

Figures illustrating normal CTA reconstructions from different anatomical regions, as used in clinical routine.



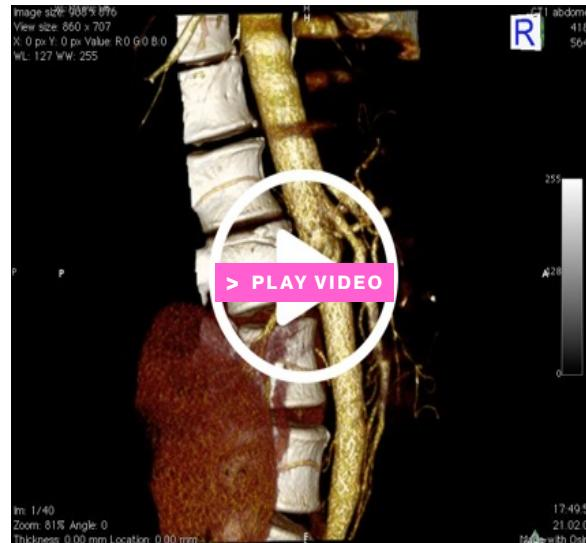

CTA 3D VR of the aorta, celiac trunk, superior mesenteric and renal arteries.

[Click to Play Video in Browser \(External\)](#)



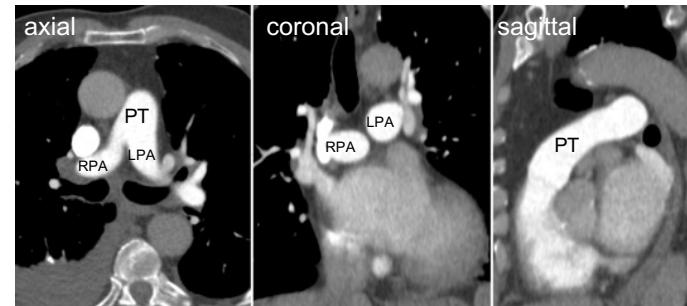

Normal CT pulmonary angiogram with 2D MPR in the axial (A), coronal (B) and sagittal planes (C). This examination is done to exclude pulmonary emboli. The goal is to opacify the pulmonary artery and its branches. Pulmonary trunk (PT); right pulmonary artery (RPA); left pulmonary artery (LPA).

## Vascular Imaging

### CHAPTER OUTLINE:

Introduction

#### Vascular Imaging Techniques

/ Computed Tomography Angiography (CTA)

Arterial Disease

Venous Disease

Vascular Tumours and Malformations

Take-Home Messages

References

Test Your Knowledge

## &lt;!&gt; ATTENTION

Vascular variants are common and can be seen in the aorta, superior and inferior vena cava and intracranially.

Even if patients are asymptomatic, it is important to recognise and precisely mention vascular variants in the radiologic report because of the following reasons:

- / To avoid confusion with vascular pathology
- / To adequately plan interventional procedures and surgery
- / To suggest the presence of other associated abnormalities

## &gt;&lt; FURTHER KNOWLEDGE

Aortic arch branching patterns

<https://www.sciencedirect.com/science/article/pii/S002252231500152X#fg1>

Figure illustrating CTA reconstructions of vascular variants.



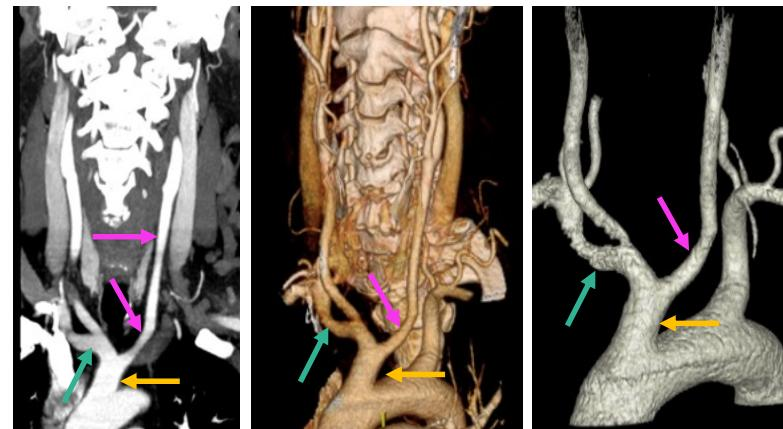

The bovine arch is the most common variant of the aortic arch in which the innominate artery (green) has a common origin (orange) as the left common carotid artery (pink). It is present in about 15% of the population and it is mostly asymptomatic. It can be associated with an aberrant left subclavian artery (also called arteria lusoria), which can cause dysphagia by compressing the oesophagus (dysphagia lusoria).

## Vascular Imaging

### CHAPTER OUTLINE:

Introduction

#### Vascular Imaging Techniques

/ Computed Tomography Angiography (CTA)

Arterial Disease

Venous Disease

Vascular Tumours and Malformations

Take-Home Messages

References

Test Your Knowledge

## / CT Venography (CTV)

CT venography (CTV) of the head (also called cerebral CTV) is performed to visualise the cerebral veins and venous sinuses filled with contrast.

### >< FURTHER KNOWLEDGE

In CTV, the scan delay must be adapted (later acquisition compared to CTA). Usually, the scan delay is about  $\geq 45$  s after injection. Reconstructions are similar as for CTA (see previously).



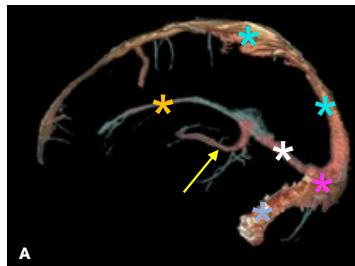

Sagittal (A) and sagittal oblique (B) 3D VR of a normal cerebral CTV. Superior sagittal sinus (turquoise asterisk); Inferior sagittal sinus (orange asterisk); Straight sinus (white asterisk); Confluence of sinuses (pink asterisk); Transverse sinus (blue asterisk); Great cerebral vein (yellow arrow).

The goal is to assess their patency in suspected cerebral venous thrombosis and to assess the venous anatomy prior to cranial surgery.

CTV is also done to assess other venous vascular structures in the body, e.g., the internal jugular veins, subclavian or iliac veins.



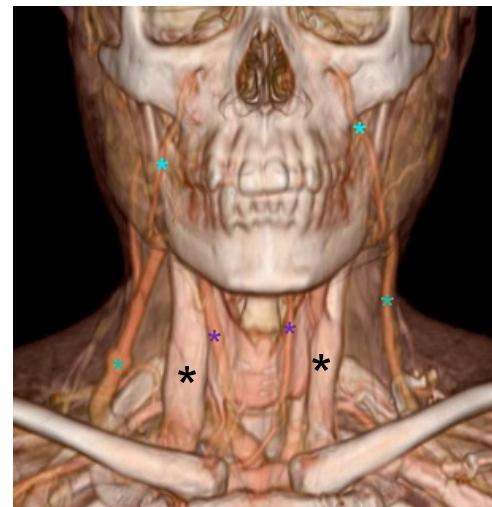

CTA 3D VR of the venous system of the neck. Internal jugular veins (\*); external jugular veins (green asterisk); anterior jugular veins (purple asterisk); facial veins (turquoise asterisk).

## / Vascular Imaging

### CHAPTER OUTLINE:

Introduction

### Vascular Imaging Techniques

/ Computed Tomography Angiography (CTA)

Arterial Disease

Venous Disease

Vascular Tumours and Malformations

Take-Home Messages

References

Test Your Knowledge

## / Main indications

### !**ATTENTION**

Main indications for CTA are:

- / Vessel stenosis
- / Trauma
- / Thrombosis / occlusion
- / Vascular tumours and non-invasive assessment of feeding arteries of tumours prior to their resection
- / Detection of ongoing bleeding
- / Aneurysms
- / Guide interventional radiologists and surgeons prior to stent placing or other surgical interventions
- / Dissection
- / Vascular malformations
- / Vascular anomalies & variants
- / Evaluation of vessel patency after treatment

## / **Vascular Imaging**

### CHAPTER OUTLINE:

Introduction

### **Vascular Imaging Techniques**

/ Computed Tomography Angiography (CTA)

Arterial Disease

Venous Disease

Vascular Tumours and Malformations

Take-Home Messages

References

Test Your Knowledge

# / Magnetic Resonance Angiography (MRA)

Magnetic resonance angiography (MRA) is an imaging method that uses a powerful magnetic field and radio waves to produce detailed images of blood vessels in the body.

Unlike traditional CTA or DSA, which use X-rays, **MRA does not use ionising radiation.**

Also, it's possible to obtain MR angiography **with** or **without** contrast media, depending on indications.

MRA is used to visualise blood vessels in almost any part of the body, including the brain, heart, kidneys, and leg blood vessels, although some limitations occur, and technical parameters have to be adjusted to perform such examinations.

## <!> ATTENTION

Always make sure that there are no contraindications for MRI!

Due to the strong magnet field, MRI cannot be always performed, for example in patients with:

- / Certain types of pacemakers
- / Certain intracranial clips
- / Certain types of cochlear implants
- / Any type of ferromagnetic metal implants

## <∞> REFERENCE

> **see eBook chapter on MRI**



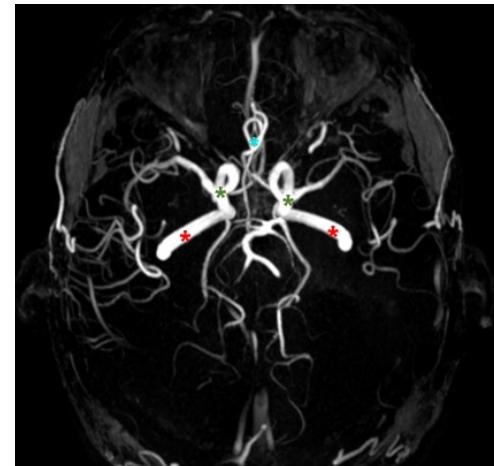

MRA using a 3D TOF sequence **WITHOUT** contrast media showing the intracranial blood vessels.

Internal carotid arteries (red asterisk); Middle cerebral arteries (green asterisk); anterior cerebral arteries (turquoise asterisk).

## >=< FURTHER KNOWLEDGE

Anatomy of the Polygon of Willis and Common Variants  
<https://doi.org/10.53347/rID-51777>

## / **Vascular Imaging**

### CHAPTER OUTLINE:

Introduction

### **Vascular Imaging Techniques**

/ Magnetic Resonance Angiography (MRA)

Arterial Disease

Venous Disease

Vascular Tumours and Malformations

Take-Home Messages

References

Test Your Knowledge

## / Without Contrast Media

The most commonly used MRI sequence to assess blood vessels without contrast media is a **3-dimensional (3D) time-of flight (TOF) sequence**. This technique assesses the differences between stationary tissues and blood flow.

### ATTENTION

Blood flow intracranially can be influenced by numerous factors:

- / Carotid artery stenosis
- / Low ejection fraction in heart
- / Competitive flow from other blood supply regions
- / Anatomical variations of Circle of Willis

It is important to keep in mind that with this sequence we don't really see the intraluminal changes, but we see blood flow changes inside the blood vessels.



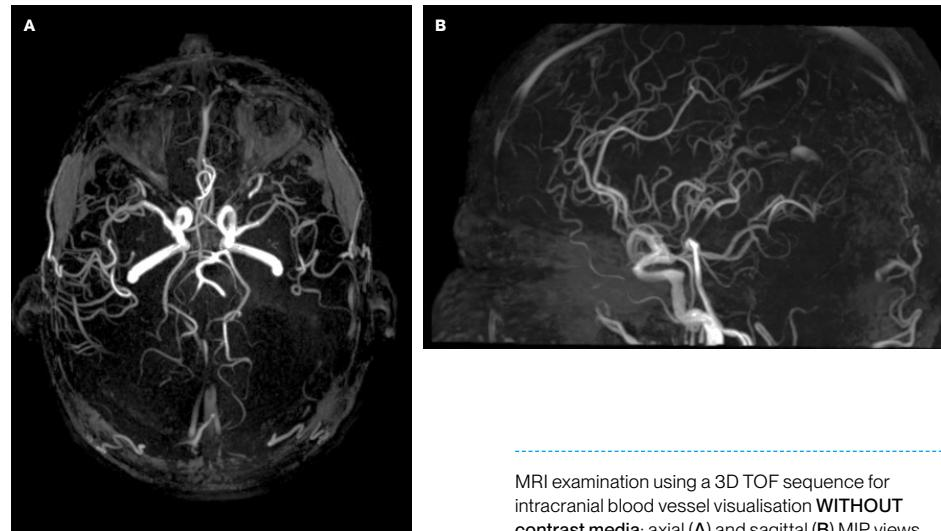

MRI examination using a 3D TOF sequence for intracranial blood vessel visualisation **WITHOUT** contrast media: axial (A) and sagittal (B) MIP views.

## Vascular Imaging

### CHAPTER OUTLINE:

Introduction

### Vascular Imaging Techniques

/ Magnetic Resonance Angiography (MRA)

Arterial Disease

Venous Disease

Vascular Tumours and Malformations

Take-Home Messages

References

Test Your Knowledge

## / Without Contrast Media

Contrast enhanced MRA (CE-MRA) is in many ways, like CTA, but a gadolinium-based contrast agent (instead of iodinated contrast) is used.

CE-MRA is an excellent alternative to CTA for vascular evaluation and follow-up without requiring iodinated contrast material and ionising radiation.

### Indications for MRA:

- / Aneurysms
- / Vasculitis
- / Cerebral artery occlusion or stenosis (non-acute setting)
- / Vascular malformations (AVM)
- / Neurovascular conflict assessment
- / Vascular anatomical variations, that could cause clinical symptoms

### ATTENTION

MRA represents a great imaging option in patients with allergy to iodine-based contrast material!

### REFERENCE

> see eBook chapter on Contrast Media



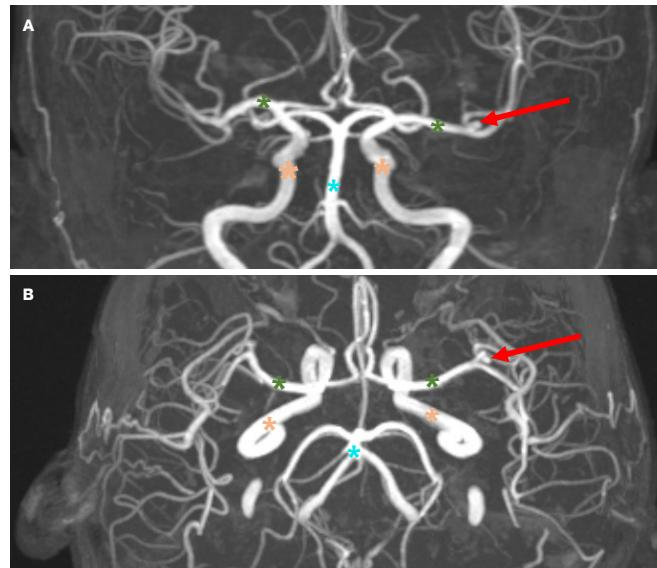

MRA WITH contrast media (MIP reconstruction) is particularly good for the detection of aneurysms. Frontal (A) and axial (B) views. Note focal dilatation of the left MCA (green asterisk) representing an aneurysm (arrow).

Internal carotid arteries (orange asterisk);  
Middle cerebral arteries, MCAs (green asterisk);  
Basilar artery (turquoise asterisk).

## / Vascular Imaging

### CHAPTER OUTLINE:

Introduction

### Vascular Imaging Techniques

/ Magnetic Resonance Angiography (MRA)

Arterial Disease

Venous Disease

Vascular Tumours and Malformations

Take-Home Messages

References

Test Your Knowledge

## / With Contrast Media

Rapid gradient echo sequences are particularly useful when **swift image capture is needed** (scenarios where movement might compromise image quality, such as dynamic studies).

This type of quick MR sequences has various clinical applications, including:

- / Angiography
- / Cardiac imaging
- / Abdominal imaging (i.e., liver, kidneys, bowel)

MRA renal 3D  
reconstruction depicting a  
left renal artery aneurysm



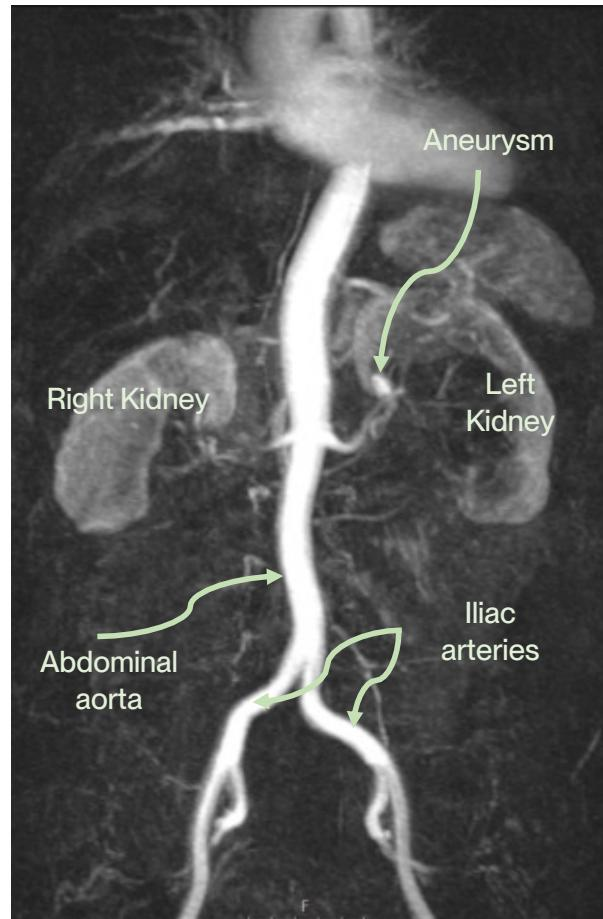

## Vascular Imaging

### CHAPTER OUTLINE:

- Introduction
- Vascular Imaging Techniques**
  - / Magnetic Resonance Angiography (MRA)
- Arterial Disease
- Venous Disease
- Vascular Tumours and Malformations
- Take-Home Messages
- References
- Test Your Knowledge

MRA provides a 3D alternative to CTA for the evaluation of peripheral arterial disease (PAD). Although CTA has a high diagnostic performance to detect arterial stenoses and occlusion, calcifications and metallic stents can hinder the evaluation of vessel patency. > see figure on the right.

Newer technical developments, e.g., image subtraction and/or energy subtraction, as well as ultra-high-resolution CT are increasingly used to overcome the current limitations of conventional CTA.

MRA can also better evaluate run-off vessels because of its ability to detect blood flow with lower velocities than other imaging modalities.

MRA is equally considered the gold standard in inflammatory or degenerative changes of vessel walls.



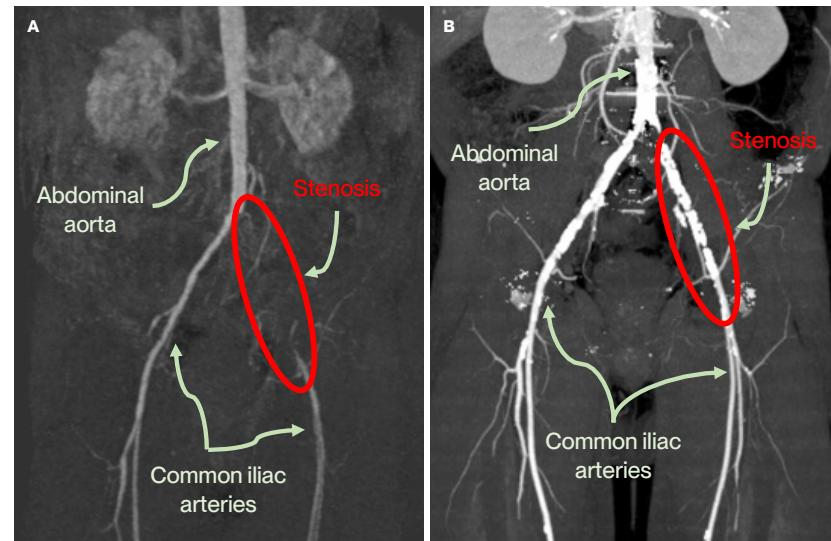

MRA of the proximal part of the lower limbs (A) versus conventional CTA (B) of the same region in the same patient. Note improved visualisation of a long segment stenosis of the left common iliac artery on the MRA in comparison to the conventional CTA. Extensive calcifications on the left impair assessment of vessel patency on the conventional CTA image.

## Vascular Imaging

### CHAPTER OUTLINE:

Introduction

#### Vascular Imaging Techniques

/ Magnetic Resonance Angiography (MRA)

Arterial Disease

Venous Disease

Vascular Tumours and Malformations

Take-Home Messages

References

Test Your Knowledge

# / Positron Emission Tomography Computed Tomography (PET CT)

FDG PET CT (> see chapter on nuclear medicine) is a well-established hybrid imaging technique mainly used for oncologic indications. Nevertheless, PET CT can also be used to image inflammatory and infectious conditions.

The main indications for FDG PET CT in vascular diseases include atherosclerosis, vasculitis and complications of vascular grafts.

Because an atheromatous plaque represents an area of dynamic inflammation (see next pages), FDG PET CT can characterise the inflammatory state of a plaque. Vulnerable active plaques with a high risk of rupture

accumulate FDG whereas calcified inactive plaques do not.

## ATTENTION

Higher FDG uptake in carotid plaques is associated with a higher risk of stroke.



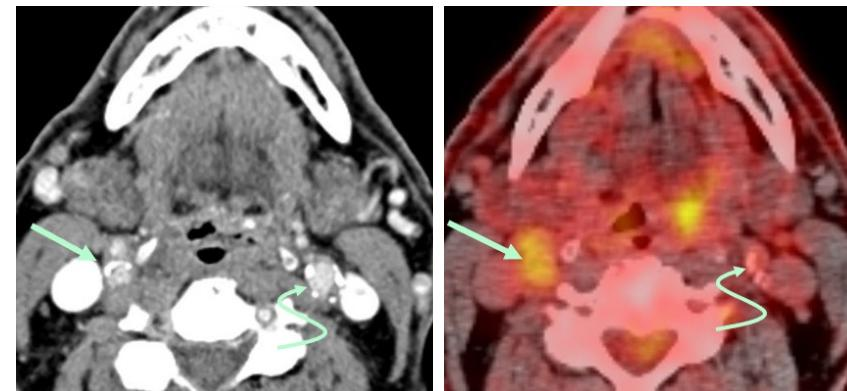

Focal, patchy FDG uptake in an active atherosclerotic plaque at the right carotid bifurcation (straight arrows) seen on a PET CT scan performed for follow-up purposes of a head and neck squamous cell carcinoma patient. Note that although both carotid bifurcations have mixed plaques, FDG uptake is seen only on the right. Mixed inactive plaque (curved arrows) on the left.

## Vascular Imaging

### CHAPTER OUTLINE:

Introduction

**Vascular Imaging Techniques**

/ PET CT

Arterial Disease

Venous Disease

Vascular Tumours and Malformations

Take-Home Messages

References

Test Your Knowledge

FDG PET CT can detect vessel wall inflammation in **Large Vessel Vasculitis (LVV)** before the development of obvious morphologic vessel wall changes. Typically, FDG PET CT in LVV reveals smooth, continuous and circumferential FDG uptake of the large vessel walls as opposed

to the focal and discontinuous uptake in atherosclerosis.

**Infection of vascular prosthetic grafts** can be difficult to diagnose especially in cases with low-grade infection. FDG PET CT is very useful in this clinical situation as infected grafts typically

show intense FDG uptake, either focal or focal-on-diffuse.



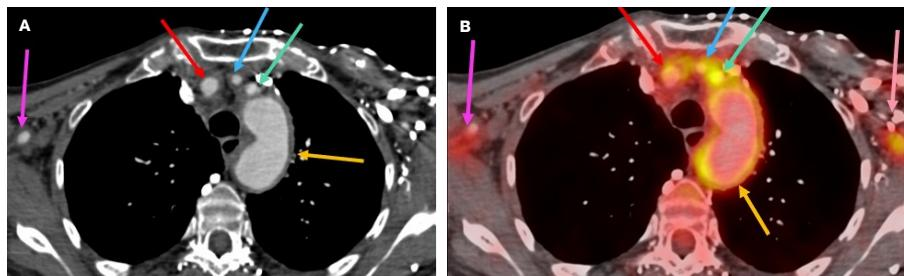

FDG PET CT in LVV. Contrast-enhanced CT (A) and corresponding fused PET CT image (B): regular thickening (3.9 mm) and smooth and linear FDG uptake of the wall of the aorta (orange arrow) and its branches (left common carotid artery (turquoise arrow), right common carotid artery (blue arrow), brachiocephalic trunk (red arrow), right axillary (magenta arrow) and left axillary (light pink arrow) arteries. PET Maximum Intensity Projection (MIP) image (C): characteristic smooth linear increased FDG uptake (SUV max = 5.7) of the aorta and its branches. Note also FDG uptake of the subclavian (green arrow), vertebral (dark blue arrow) and common, superficial and profound femoral arteries (curved purple arrows) on this MIP.



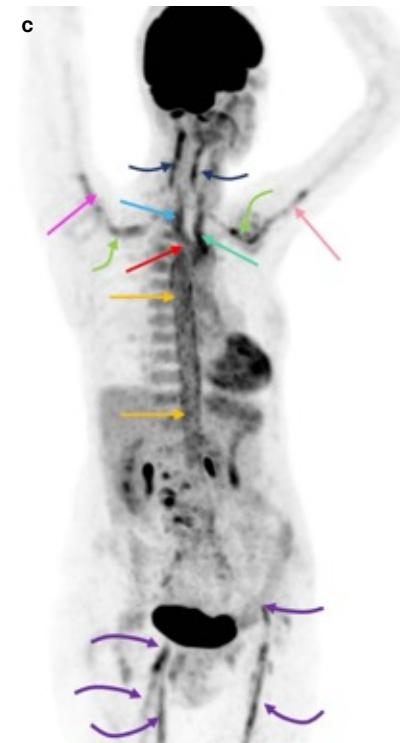

## Vascular Imaging

### CHAPTER OUTLINE:

Introduction

**Vascular Imaging Techniques**

/ PET CT

Arterial Disease

Venous Disease

Vascular Tumours and Malformations

Take-Home Messages

References

Test Your Knowledge

# / Arterial Disease

## Vascular Imaging

### CHAPTER OUTLINE:

Introduction

Vascular Imaging  
Techniques

**Arterial Disease**

Venous Disease

Vascular Tumours  
and Malformations

Take-Home Messages

References

Test Your Knowledge

# Atherosclerosis

**Atherosclerosis** is a progressive disease characterised by the accumulation of lipids and fibrous elements in large arteries. Atheromatous plaques **begin as fatty streaks composed of lipid-laden macrophages** (foam cells). This process begins in childhood but not all fatty streaks progress to plaques.

A plaque is a raised focal lesion within the intima. It consists of a necrotic core (lipids, foam cells and debris) surrounded by inflammatory cells, smooth muscle cells and neovascularisation can also be present. All of it is covered by a fibrous plaque. Plaques often undergo **calcification**.

The underlying pathogenesis is believed to involve **chronic endothelial injury (intima)** which results in an **inflammatory response**, accumulation of **lipids**, platelet aggregation and activation of smooth muscle cells.

Plaques form most commonly in large elastic arteries (e.g., aorta, carotid and iliac arteries), and

large and medium-sized muscular arteries (e.g., coronary, renal, lower limb, mesenteric and cerebral vessels). They are most prominent at branching points and at ostia of major branches.

## ATTENTION

**Vulnerable plaque** = plaque susceptible to complications

Alternative acceptable terms include high-risk plaque, dangerous plaque, unstable plaque.

Plaque rupture is responsible for 70% of fatal acute myocardial infarction and/or sudden coronary death.

## Vascular Imaging

### CHAPTER OUTLINE:

Introduction

Vascular Imaging Techniques

**Arterial Disease**  
/ Atherosclerosis

Venous Disease

Vascular Tumours and Malformations

Take-Home Messages

References

Test Your Knowledge

**CHAPTER OUTLINE:**

Introduction

 Vascular Imaging  
Techniques

**Arterial Disease**

/ Atherosclerosis

Venous Disease

 Vascular Tumours  
and Malformations

Take-Home Messages

References

Test Your Knowledge



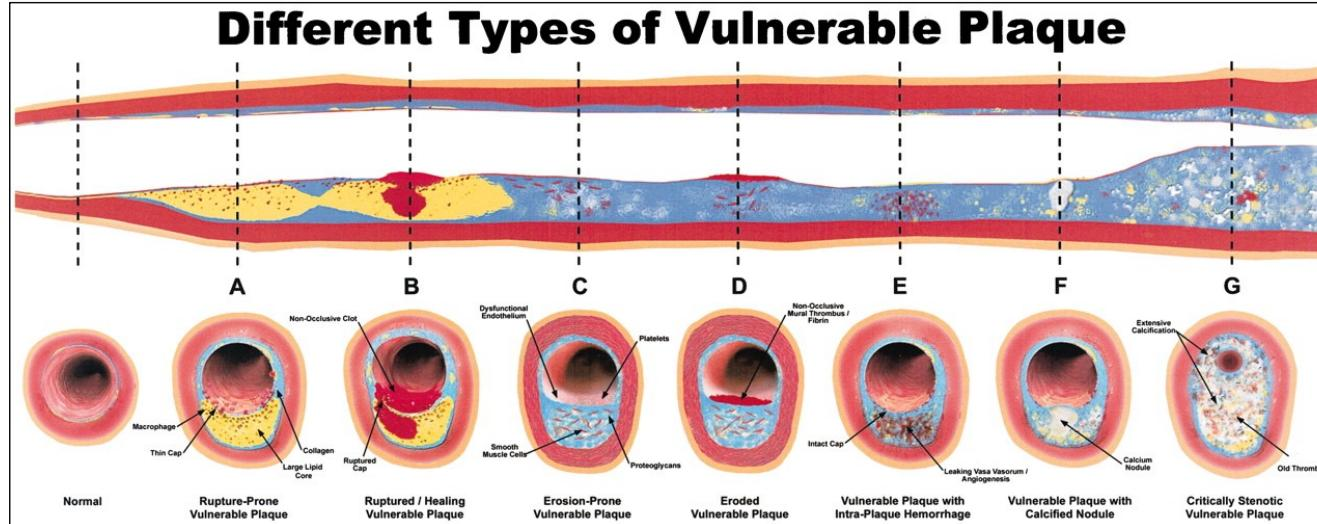

A. Rupture-prone plaque with large lipid core and thin fibrous cap infiltrated by macrophages. B. Ruptured plaque with subocclusive thrombus and early organisation. C. Erosion-prone plaque with proteoglycan matrix in a smooth muscle cell-rich plaque. D. Eroded plaque with sub-occlusive thrombus. E. Intraplaque haemorrhage secondary to leaking vasa vasorum. F. Calcific nodule protruding into the vessel lumen. G. Chronically stenotic plaque with severe calcification, old thrombus and eccentric lumen.

**REFERENCE**

Figure reproduced from: Morteza Naghavi. From Vulnerable Plaque to Vulnerable Patient. Circulation 108 (14); 1664-1672  
 DOI: (10.1161/01.CIR.0000087480.94275.97)

CT, MRI, ultrasound (including intravascular ultrasound) and - more recently - **optical coherence tomography (OCT)** are used to analyse

the atherosclerotic plaque structure, thus playing an important role in therapeutic decisions.



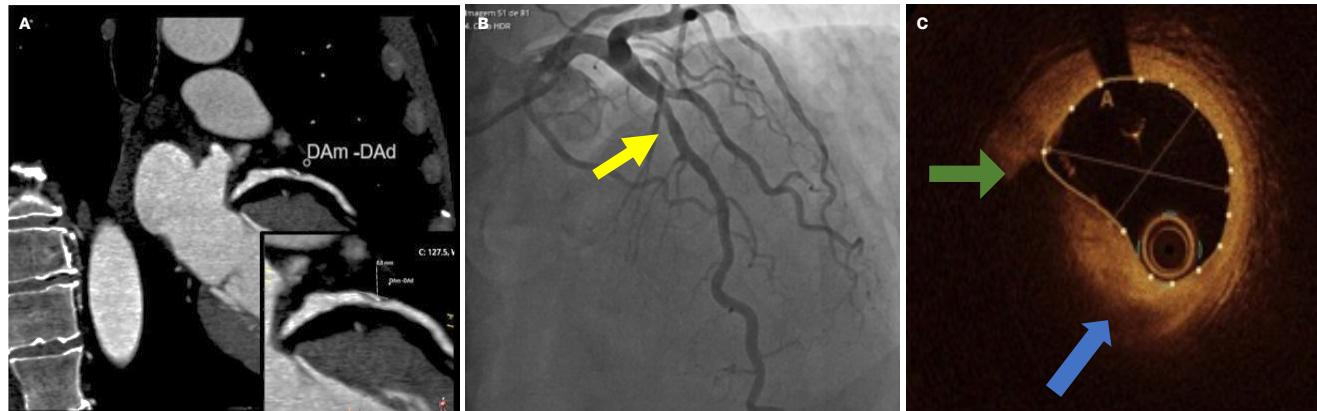

A. CT angiography of a patient with ECG changes (Biphasic T waves in precordial leads, and T wave inversion in precordial leads) showing mid left descending artery (LAD) moderate plaque lesion with unstable features with a 50-69% reduction of vessel calibre. B. Coronarography demonstrating a non-significant 40% stenotic segment of the LAD (yellow arrow). C. OCT at the stenotic segment showing a thin cap fibroatheroma (blue arrow) with a small rupture area (green arrow) and an overall 70% stenosis area.

## <∞> REFERENCE

The role of optical coherence tomography in coronary intervention. <https://www.ncbi.nlm.nih.gov/pmc/articles/PMC3295975/> Terashima M, Kaneda H, Suzuki T. Korean J Intern Med. 2012 Mar;27(1):1-12. doi: 10.3904/kjim.2012.27.1.1. Epub 2012 Feb 28. PMID: 22403493; PMCID: PMC3295975.

# Vascular Imaging

## CHAPTER OUTLINE:

Introduction

Vascular Imaging Techniques

Arterial Disease

/ Atherosclerosis

Venous Disease

Vascular Tumours and Malformations

Take-Home Messages

References

Test Your Knowledge

A plaque can gradually enlarge, it can rupture and it can facilitate thrombus formation. The consequences are:

- / **Critical stenosis** (= severe arterial narrowing with a significantly reduced maximal flow capacity in the distal vascular bed; typically, 60%-75% reduction in diameter of a large artery)
- / **Ischaemia** (= insufficient blood flow to provide adequate oxygenation); ischaemia leads to tissue hypoxia or anoxia. Ischaemia can manifest with pain (e.g., angina, intermittent claudication) and/or loss of function (e.g., neurologic dysfunction)
- / **Aneurysm formation** due to atrophy of the underlying media by the enlarging plaque

#### REFERENCE

- > see eBook chapter on Central Nervous System

## Vascular Imaging

### CHAPTER OUTLINE:

- Introduction
- Vascular Imaging Techniques
- Arterial Disease**
  - / Atherosclerosis
- Venous Disease
- Vascular Tumours and Malformations
- Take-Home Messages
- References
- Test Your Knowledge

## / Middle Cerebral Artery (MCA) Occlusion



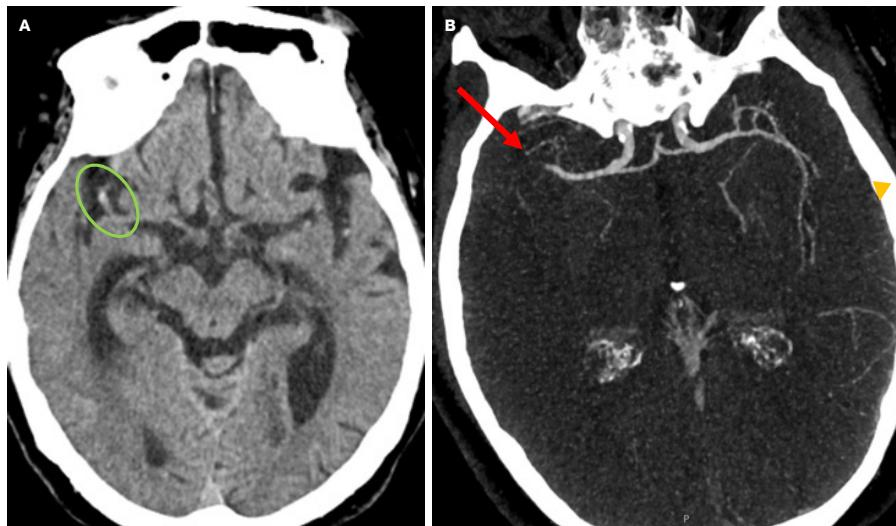

**A:** CT without contrast media showing a hyperdense structure in the M1 segment of the middle cerebral artery (MCA, green circle) corresponding to a fresh thrombus, which has higher density than the surrounding tissues and thus appears brighter (denser). This is called the **hyperdense clot sign**. **B:** CT angiography Maximum Intensity Projection (MIP) shows absent contrast material opacification distal to the clot (arrow) due to MCA occlusion by the fresh clot. Note normal opacification of the contralateral MCA (arrow). **C and D:** DSA shows occlusion at the M1 MCA segment (green circle). **E:** Control DSA after image guided thrombectomy shows reperfusion of MCA (red circle).



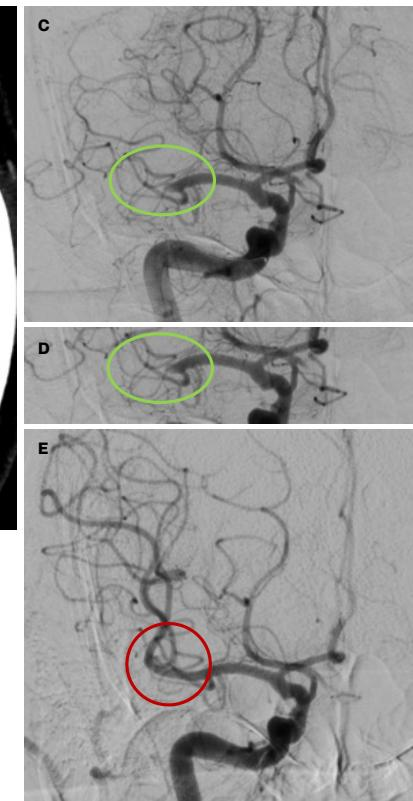

## Vascular Imaging

### CHAPTER OUTLINE:

Introduction

Vascular Imaging Techniques

#### Arterial Disease

/ Atherosclerosis

Venous Disease

Vascular Tumours and Malformations

Take-Home Messages

References

Test Your Knowledge

**Peripheral arterial disease (PAD)** is a common condition caused by atherosclerosis. It manifests with stenosis and/or thrombus formation or complete occlusion.

PAD can lead to limb ischaemia, which can present clinically with intermittent claudication in mild to moderate PAD (ischaemic pain during exercise due to tissue hypoxia caused by higher oxygen demand), with rest pain, ischaemic ulcers or gangrene.

Typically, the femoral and popliteal arteries are most often affected. Calcified atherosclerotic plaques along the vessels are common.

Stenoses and occlusions can be single, multiple, with or without calcification, with or without collateral vessels.

#### ATTENTION

Both CTA and MRA can be used to assess PAD manifestations (stenosis, occlusion and collateral vessels).

However, MRA tends to sometime overestimate stenosis severity.

DSA is considered the gold standard for assessing PAD manifestations. In addition to its diagnostic value, DSA also allows radiological interventional endovascular therapy.

## Vascular Imaging

### CHAPTER OUTLINE:

Introduction

Vascular Imaging Techniques

Arterial Disease  
/ Atherosclerosis

Venous Disease

Vascular Tumours and Malformations

Take-Home Messages

References

Test Your Knowledge

# / Superficial Femoral Artery Stenosis and Interventional Endovascular Radiologic Treatment



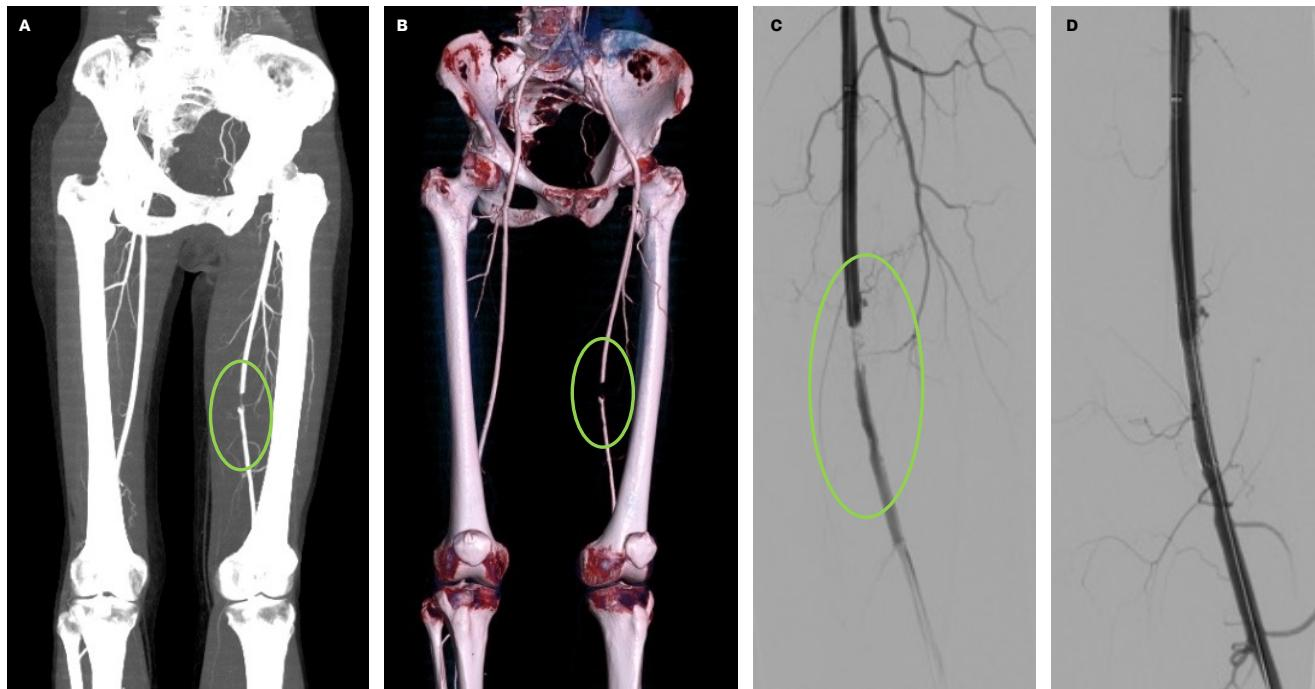

A and B: CTA with MIP and Volume rendering Technique (VRT) reconstruction depicting a left superficial artery stenosis (green circle). C and D: Lower limb DSA showing how interventional radiologic vascular treatment is performed with stenting (first passage of a guide wire – image C) and then stent placement (in D).

## Vascular Imaging

### CHAPTER OUTLINE:

- Introduction
- Vascular Imaging Techniques
- Arterial Disease**
  - / Atherosclerosis
- Venous Disease
- Vascular Tumours and Malformations
- Take-Home Messages
- References
- Test Your Knowledge

# / Pulmonary Embolism (PE)

Pulmonary embolism (PE) is defined as occlusion of a pulmonary artery or its branches. Most often it is caused by a clot traveling from the deep venous system (DVT emboli). Other rarer causes include fat, amniotic fluid, air or septic emboli.

One should always suspect acute PE in a patient with a history of:

- / Sudden onset dyspnea
- / Pleuritic chest pain
- / Tachycardia
- / Hypoxia (proven by arterial blood gas test)

## ATTENTION

PE has a broad spectrum of symptoms. Several “scores” exist to stratify the probability of having PE (e.g., Well’s score, Geneva Score).

CTA is the gold standard for the diagnosis of a suspected PE.



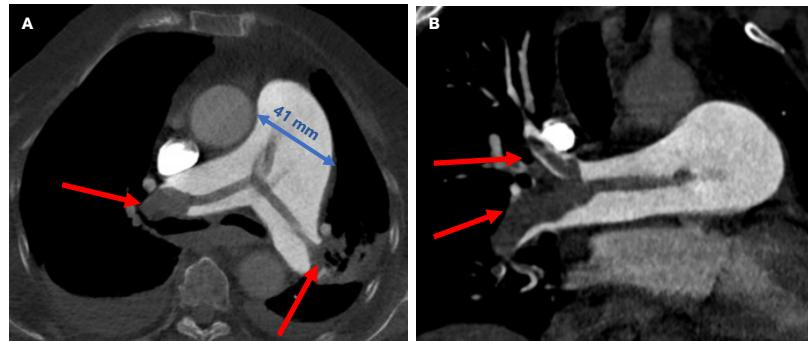

A (axial CT) and B (coronal CT image): CTA showing saddle pulmonary embolism (arrows) affecting the left and right pulmonary artery and segmental branches. Note enlargement of the pulmonary artery trunk (usually < 30 mm).

## ATTENTION

## FURTHER KNOWLEDGE

PE is stratified based on the haemodynamic burden to guide treatment and need for surgical intervention. PE is divided into 3 main severity groups:

- / High risk-PE in the presence of hypotension (not caused by arrhythmia)
- / Intermediate risk-PE without hypotension but with signs of myocardial damage or right ventricle (RV) dysfunction
- / Low risk-PE without hypotension or signs of myocardial damage or RV dysfunction

# Vascular Imaging

## CHAPTER OUTLINE:

Introduction

Vascular Imaging Techniques

Arterial Disease

/ Pulmonary Embolism

Venous Disease

Vascular Tumours and Malformations

Take-Home Messages

References

Test Your Knowledge

**ATTENTION**

PE treatment depends on risk stratification:

- / Low risk- usually treated with anti-coagulation therapy
- / Intermediate risk- can be treated with anti-coagulation alone or interventions (catheter guided thrombolysis and aspiration thrombectomy) depending on co-morbidities, evolution and other risk factors
- / High risk- systemic thrombolysis or local interventions (aspiration thrombectomy / open surgical embolectomy



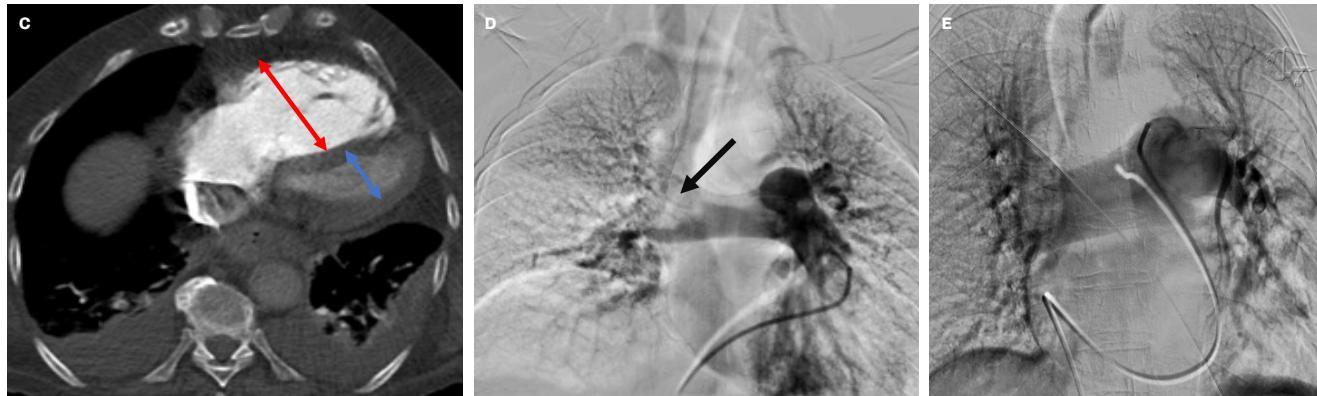

C: CTA (continuation of the figure shown on the previous slide). Note enlargement of the right ventricle (RV) with interventricular septal deviation towards the left ventricle (LV) – indicative of a  $RV/LV$  ratio  $> 1$ , indicative of **right ventricle dysfunction**. This is a case of an intermediate risk PE (also known as sub-massive). D: This patient underwent catheter guided thrombectomy of the bilateral thrombi (note filling defect of the right pulmonary artery – arrow). E: final result after thrombectomy with complete opacification of the bilateral pulmonary arteries by the injected contrast material.

## Vascular Imaging

### CHAPTER OUTLINE:

Introduction

Vascular Imaging Techniques

Arterial Disease

/ Pulmonary Embolism

Venous Disease

Vascular Tumours and Malformations

Take-Home Messages

References

Test Your Knowledge

# / Dissection

Aortic dissection is defined as a **tear in the inner wall of the aorta**, with further inner layer separation (or dissection) leading to the formation of a second blood-filled channel within the wall of the aorta.

This can lead to a loss of blood flow to vital organs and can be life-threatening if not treated promptly.



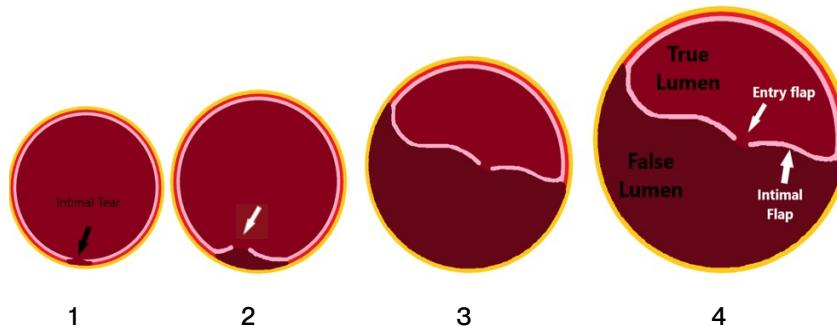

Signs and symptoms of aortic dissection may include:

- / Sudden chest or back pain
- / Difficulty breathing
- / Dizziness/loss of consciousness
- / Blood pressure difference between both arms  $\geq 20$  mmHg

Pathogenesis and stages of aortic dissection:

1. Aortic dissection starts from an intimal tear within the aorta
2. Blood enters and infiltrates the media (arrow)
3. A false channel or lumen is created separating the intima from the rest of the aortic wall
4. The displaced intimal flap may cause obstruction of a branch vessel which may result in end-organ hypo-perfusion

## / Vascular Imaging

### CHAPTER OUTLINE:

Introduction

Vascular Imaging Techniques

#### Arterial Disease

/ Dissection

Venous Disease

Vascular Tumours and Malformations

Take-Home Messages

References

Test Your Knowledge

## / Aortic Arch Dissection Classification

The most common aortic dissection classification systems are Stanford and DeBakey.

**Stanford classification** is based on the location of the intimal tear:

- / **Type A:** involves any part of the aorta proximal to the origin of the left subclavian artery (ascending aorta)
- / **Type B:** Dissection involving the descending aorta (with proximal tear distal to the origin of left subclavian artery)



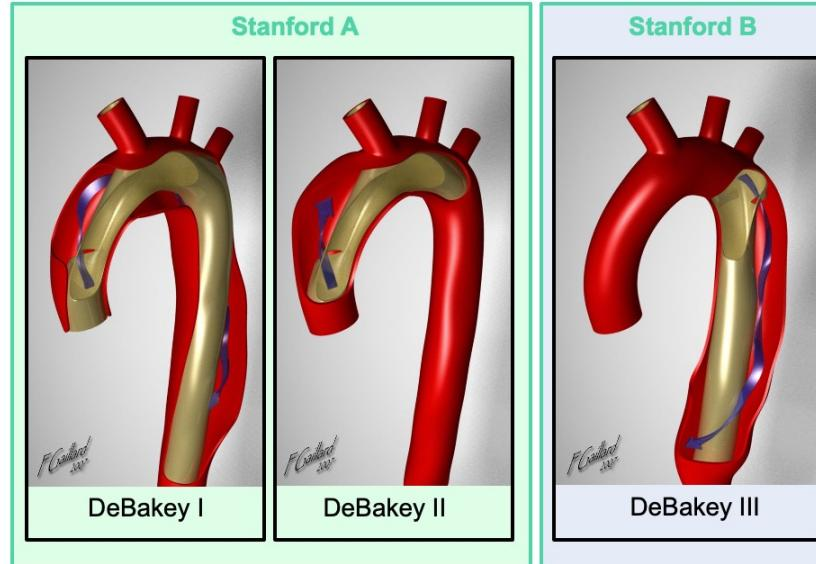

### >< FURTHER KNOWLEDGE

Consensus statement from society of Vascular surgery and Society of Thoracic Surgeons

<https://www.sciencedirect.com/science/article/pii/S000349751931687X?via%3Dihub>

Figures: Case courtesy of Frank Gaillard, Radiopaedia.org, rID: 7640

## / Vascular Imaging

### CHAPTER OUTLINE:

- Introduction
- Vascular Imaging Techniques
- Arterial Disease**
  - / Dissection
  - Venous Disease
  - Vascular Tumours and Malformations
- Take-Home Messages
- References
- Test Your Knowledge

## Vascular Imaging

DeBakey classification (Type I-III):

- / **Type I:** Ascending and Descending aorta (= Stanford A)
- / **Type II:** involves ascending aorta only (= Stanford A)
- / **Type III:** involves descending aorta only, starting after branching of the left subclavian artery (= Stanford B)



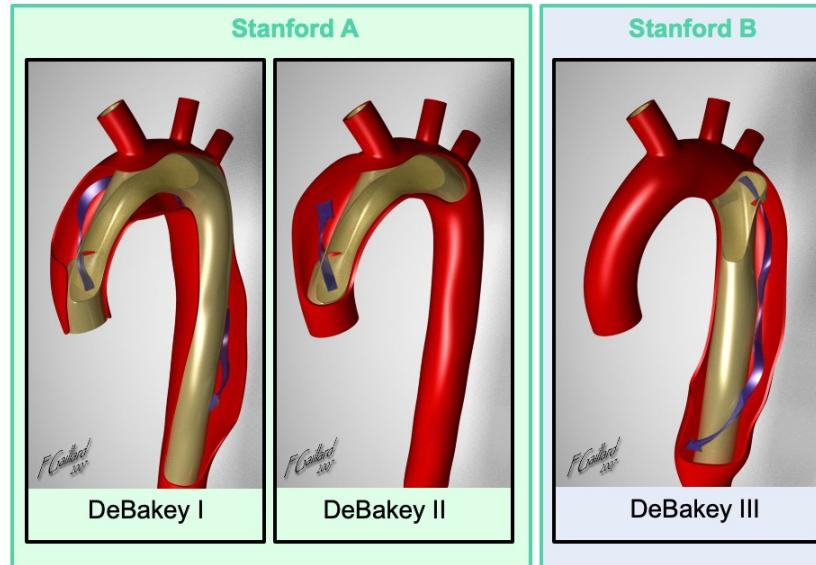

### CHAPTER OUTLINE:

- Introduction
- Vascular Imaging Techniques
- Arterial Disease**
  - / Dissection
- Venous Disease
- Vascular Tumours and Malformations
- Take-Home Messages
- References
- Test Your Knowledge

**ATTENTION**

The division between Type A and Type B dissection is very important as it usually guides treatment:

**Type A** dissections can lead to thrombosis of the coronary arteries and have an increased risk of rupture and cardiac tamponade = **Urgent surgical intervention!**

**Type B** dissections are usually **treated conservatively** with blood pressure control.

**Stanford Type A dissection**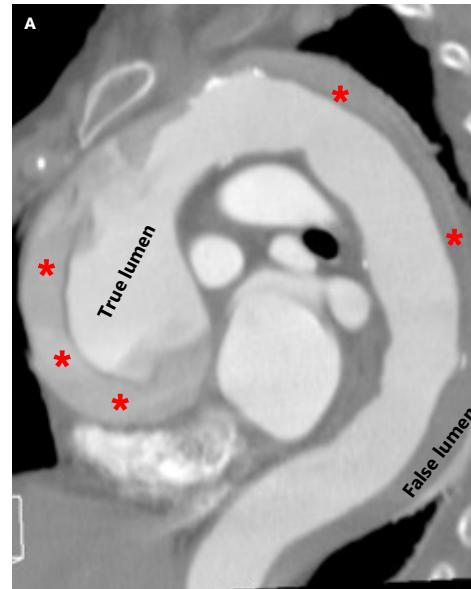 **Stanford Type B dissection**

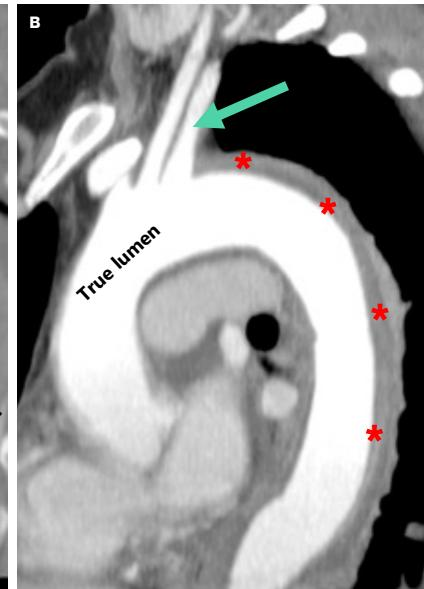

CTA of the aorta in arterial phase: Oblique sagittal CTA reconstruction (A) showing dissection (\*) of the ascending and descending aorta - Stanford Type A dissection (DeBakey I). Sagittal CTA reconstruction in a different patient showing dissection of the descending aorta, distal to the branching of the left subclavian artery (arrow) – Stanford Type B dissection (DeBakey III)

# Vascular Imaging

**CHAPTER OUTLINE:**

Introduction

Vascular Imaging Techniques

**Arterial Disease**

/ Dissection

Venous Disease

Vascular Tumours and Malformations

Take-Home Messages

References

Test Your Knowledge

## Stanford Type A dissection

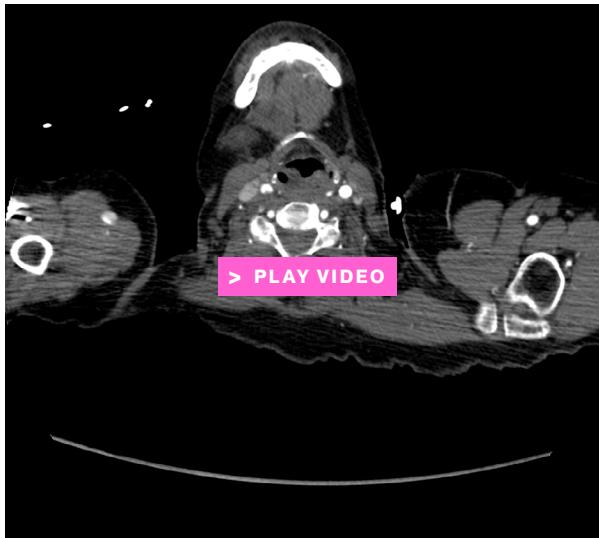

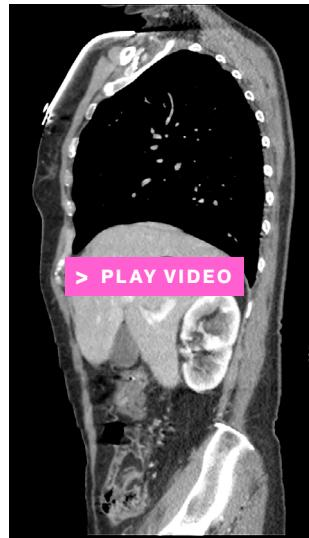

CTA of the aorta (videos): Axial and sagittal reconstructions showing the dissection starting in the ascending aorta and extending all the way to the suprarenal abdominal aorta – Stanford Type A dissection.

Click to Play Video in Browser (External)

### !**ATTENTION**

Did you notice the right common carotid artery thrombosis?



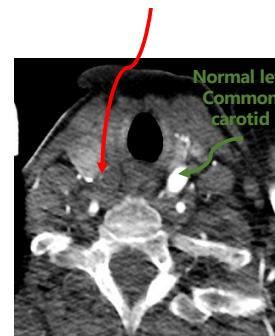

### CHAPTER OUTLINE:

Introduction

Vascular Imaging Techniques

**Arterial Disease**

/ Dissection

Venous Disease

Vascular Tumours and Malformations

Take-Home Messages

References

Test Your Knowledge

## Stanford Type B dissection



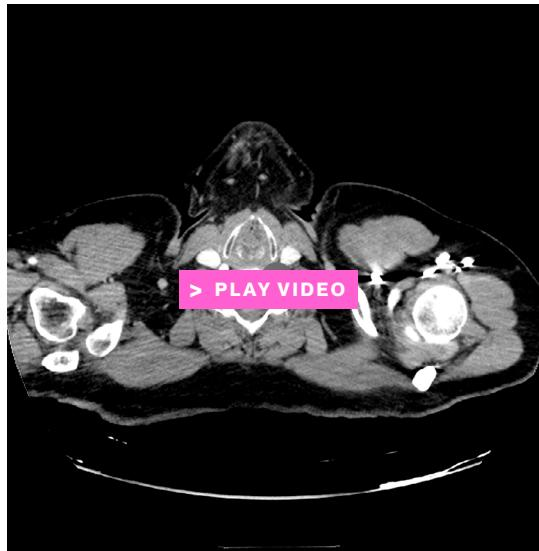

CTA of the aorta (videos): Axial and coronal reconstructions showing dissection starting below the left subclavian artery and extending to the infra-renal aorta – Stanford Type B dissection.

&lt;!&gt; ATTENTION

&gt;&lt; FURTHER KNOWLEDGE

Some clues to distinguish the true lumen from the false lumen in a dissection:

False lumen:

- / Larger than true lumen
- / Delayed enhancement
- / Outer curve of the arch
- / Usually, origin of left renal artery
- / Beak-sign (wedges around true lumen)

True lumen:

- / Smaller than false lumen
- / Surrounded by calcifications (when present)
- / Usually origin of celiac trunk, superior mesenteric artery and right renal artery



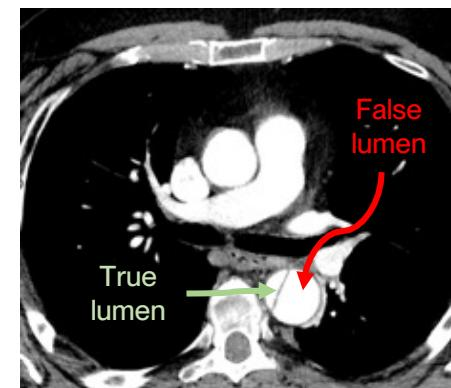

## Vascular Imaging

## CHAPTER OUTLINE:

Introduction

Vascular Imaging Techniques

## Arterial Disease

/ Dissection

Venous Disease

Vascular Tumours and Malformations

Take-Home Messages

References

Test Your Knowledge

# / Aneurysm

An aneurysm is an abnormal dilatation in a blood vessel due to the weakness of the vessel wall. While aneurysms can affect any blood vessel, they are most common in arteries rather than veins.

Aneurysms can be a **true** or **false**.

A **true** aneurysm contains all the three layers of the arterial wall (intima, media and adventitia)

On the other hand, a **false** aneurysm (also known as pseudoaneurysm), involves only the adventitia.

According to their shape, they can be **saccular** or **fusiform**.



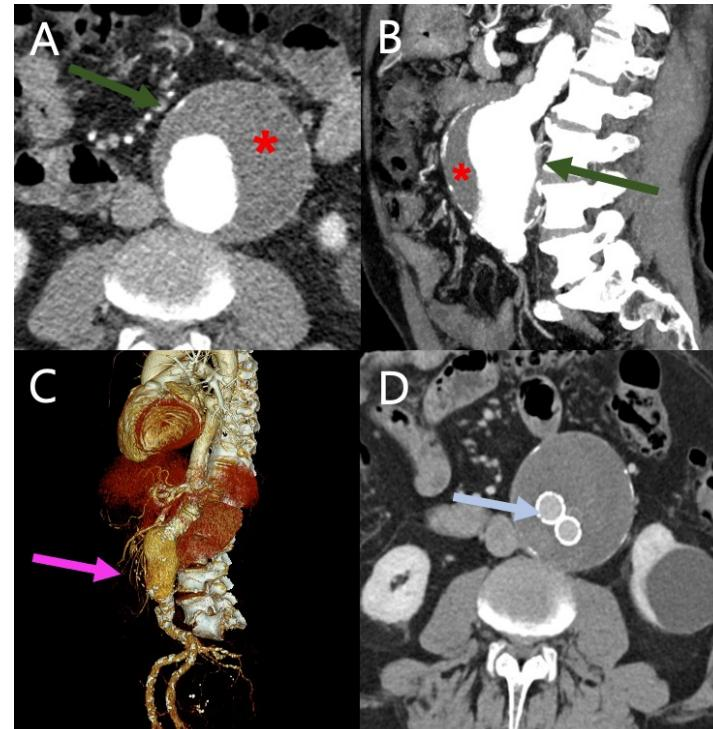

Images A, B: CTA of a fusiform infra-renal abdominal aortic aneurysm (green arrows) measuring 7 x 7 cm (axial) and 11 cm (cranio-caudal extension). There is circumferential thrombosis (area with no enhancement surrounding the lumen with contrast) (\*) measuring 13 mm. C: 3D reconstruction demonstrating the aneurysm (pink arrow). D: CTA axial slice showing abdominal aneurysm excluded by an Endovascular aortic repair (EVAR) graft (blue arrow).

## / Vascular Imaging

### CHAPTER OUTLINE:

Introduction

Vascular Imaging Techniques

#### Arterial Disease

/ Aneurysm

Venous Disease

Vascular Tumours and Malformations

Take-Home Messages

References

Test Your Knowledge

## / Renal Artery Aneurysm

## Vascular Imaging

### CHAPTER OUTLINE:

Introduction

Vascular Imaging Techniques

Arterial Disease

/ Vasculitis

Venous Disease

Vascular Tumours and Malformations

Take-Home Messages

References

Test Your Knowledge



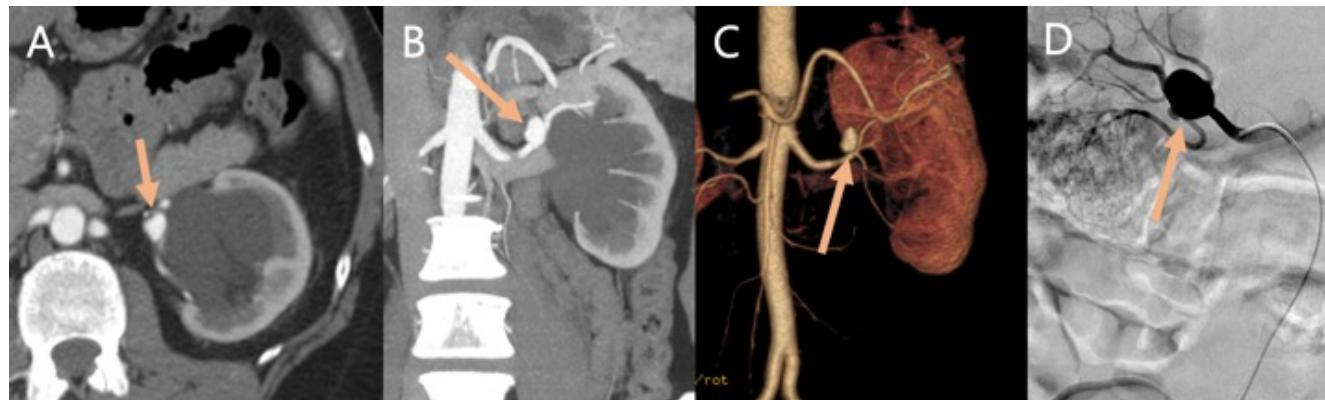

Images A-D: Aneurysms of the renal arteries.

A: Focal dilatation of the left renal artery at the renal hilum (arrow).

B: MIP coronal reconstruction showing enhancement of the blood vessels and of the left renal artery aneurysm (arrow).

C: 3D reconstruction of the abdominal aorta, left and right renal arteries with improved visualisation of the renal artery saccular aneurysm (arrow).

D is an example of a DSA of another patient with a right renal artery fusiform aneurysm involving the origin of the 3 renal branches (arrow).

## / Vasculitis

Vasculitis = generalised vessel inflammation. It can have many different clinical presentations and can involve any organ in the human body. Most vasculitis types are the consequence of immune related phenomena.

There are several classification systems, that partially overlap. The **Revised International Chapel Hill Consensus Conference Nomenclature of Vasculitis** distinguishes between primary and secondary vasculitis.

**Primary vasculitis** – The aetiology is unknown; these are heterogeneous, multi-system disorders characterised by inflammation and necrosis of large (e.g., Takayasu arteritis), medium (e.g., polyarteritis nodosa) and small blood vessels (e.g., granulomatosis with polyangiitis formerly called Wegener's granulomatosis). It also includes vasculitis affecting vessels only in a single organ (e.g., aortitis), as well as variable vessel vasculitis (e.g., Behcet syndrome).

**Secondary vasculitis** – The aetiology is known or is highly suggestive. It is subdivided into – **vasculitis associated with systemic disease** (lupus vasculitis, rheumatoid vasculitis, sarcoid vasculitis) and **vasculitis associated with a probable aetiology** (hepatitis C and B vasculitis, syphilis associated aortitis, vasculitis secondary to bacterial or viral infection).

### >< FURTHER KNOWLEDGE

#### 2012 Revised International Chapel Hill Consensus Conference Nomenclature of Vasculitis

<https://onlinelibrary.wiley.com/doi/10.1002/art.37715>

Jennette, J.C., Falk, R.J., Bacon, P.A., Basu, N., Cid, M.C., Ferrario, F., Flores-Suarez, L.F., Gross, W.L., Guillemin, L., Hagen, E.C., Hoffman, G.S., Jayne, D.R., Kallenberg, C.G.M., Lamprecht, P., Langford, C.A., Luqmani, R.A., Mahr, A.D., Matteson, E.L., Merkel, P.A., Ozen, S., Pusey, C.D., Rasmussen, N., Rees, A.J., Scott, D.G.I., Specks, U., Stone, J.H., Takahashi, K., and Watts, R.A. (2013), 2012 Revised International Chapel Hill Consensus Conference Nomenclature of Vasculitides. *Arthritis & Rheumatism*, 65: 1-11. <https://doi.org/10.1002/art.37715>

## / Vascular Imaging

### CHAPTER OUTLINE:

Introduction

Vascular Imaging Techniques

**Arterial Disease**

/ Vasculitis

Venous Disease

Vascular Tumours and Malformations

Take-Home Messages

References

Test Your Knowledge

## / Takayasu Arteritis (Pulseless Disease)

= Large vessel granulomatous vasculitis typically affecting the aorta and its main branches, e.g., the common carotid arteries, brachiocephalic trunk and subclavian arteries.

After an initial systemic manifestation with fever, night sweats and arthralgia, follows a chronic phase with limb ischaemia, hypertension (renovascular), cardiac complications and pulmonary arterial involvement.

On US, there is thickening of the arterial wall  $\pm$  secondary thrombus formation  $\pm$  occlusion.

CT/MRI can additionally show vessel wall enhancement, aneurysm and pseudoaneurysm and diffuse narrowing of the distal aorta.



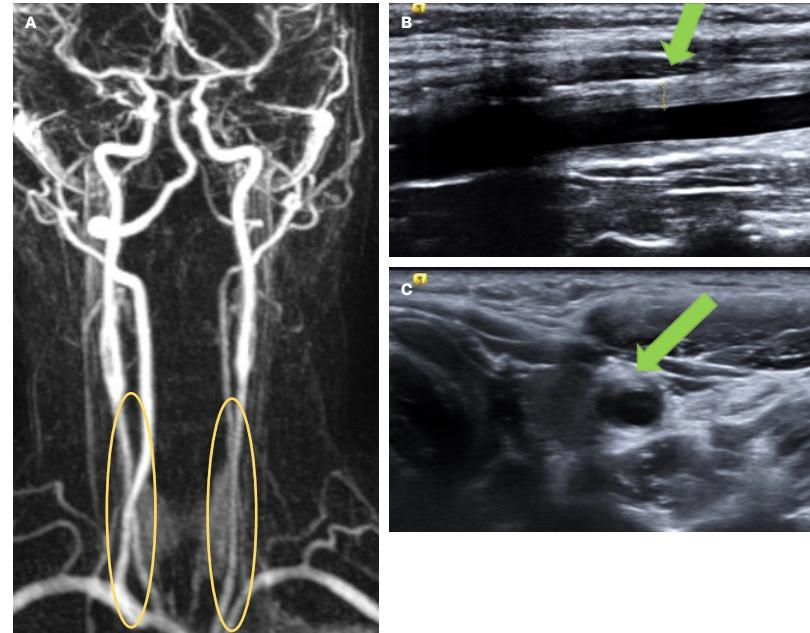

A. 3D Contrast-enhanced MRA (MIP) in a patient with Takayasu arteritis shows stenoses of the common carotid arteries, with normal sized internal and external carotids. Longitudinal (B) and axial US view (C) of neck vessels showing thickening of left common carotid artery wall.

## Vascular Imaging

### CHAPTER OUTLINE:

Introduction

Vascular Imaging Techniques

#### Arterial Disease

/ Vasculitis

Venous Disease

Vascular Tumours and Malformations

Take-Home Messages

References

Test Your Knowledge

# / Fibromuscular Dysplasia (FMD)

**Fibromuscular dysplasia (FMD)** is an idiopathic, focal, non-inflammatory and non-atherosclerotic disease that affects small and medium size arteries.

FMD most frequently affects the renal and neck arteries (carotid and vertebral). It's more prevalent in young women and is often asymptomatic.

Patients that are symptomatic usually present with:

- / Hypertension (due to renal artery stenosis, which usually is bilateral)
- / Headaches, TIA or even stroke (when the carotids and vertebral arteries are involved)
- / Myocardial infarction or angina pectoris (due to coronary involvement)

Most common radiological findings include vessels with a "string of beads appearance" due to focal stenosis intercalating with small aneurysms typically affecting the mid segment of the vessel and sparing the origins.



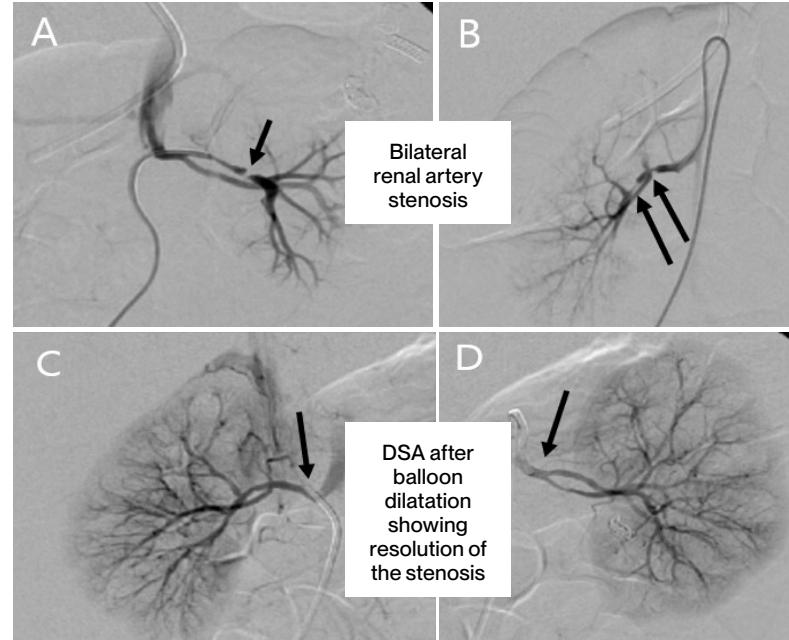

Renal DSA of the left (A) and right (B) renal arteries in a patient with bilateral FMD of the renal arteries. For endovascular treatment, the interventional radiologist performs a DSA with insertion and subsequent inflation of a balloon dilation catheter at the site of stenosis, which usually results in stenosis resolution. Right renal artery (C) and left renal artery (D) after balloon dilatation. If dilatation failure, a stent can be placed.

## / Vascular Imaging

### CHAPTER OUTLINE:

Introduction

Vascular Imaging Techniques

#### Arterial Disease

/ Fibromuscular Dysplasia

Venous Disease

Vascular Tumours and Malformations

Take-Home Messages

References

Test Your Knowledge

# / Arterial Compression Syndromes

Vascular compression syndromes can be divided into several groups: (1) a vascular structure is the "compressor"; (2) the vascular structure is the "compresssee"; (3) a vascular structure compresses another vascular structure.

Examples of vascular compression syndromes include:

- / Anomalous origin of the coronary artery (which courses between the ascending aorta and the pulmonary trunk)
- / Hypotenar hammer syndrome (compression of the ulnar artery by the hypotenar muscles)
- / Eagle syndrome (see below) and many more

## >< FURTHER KNOWLEDGE

### Eagle Syndrome

= elongation of the styloid process causing pain due to compression of the cranial nerves IX (glossopharyngeal nerve) or X (vagus nerve) or due to compression of the carotid artery, in which case the pain is mediated by the sympathetic plexus along the carotid artery. Compression of the carotid artery can also lead to stroke.

An elongated styloid process measures  $> 3$  cm. It can be unilateral or bilateral.

Not all patients with an elongated styloid process are symptomatic. In fact, the vast majority are asymptomatic. In symptomatic patients, resection of the styloid process is carried out, which leads to immediate symptom relief.



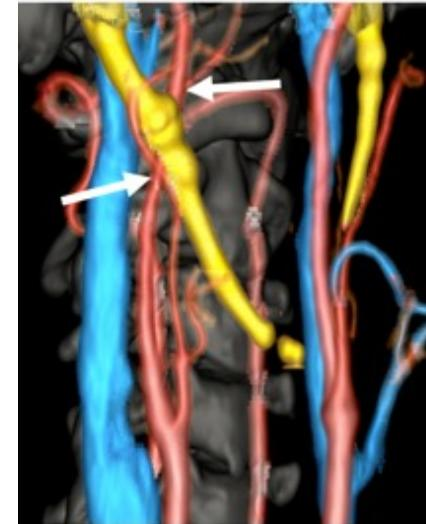

Eagle syndrome with compression of the internal carotid artery. Compression of the internal carotid artery (arrows) by the calcified stylohyoid ligament (rendered in yellow). Arteries are rendered in red, veins in blue. This is a 3D reconstruction from a contrast-enhanced CT.

## / Vascular Imaging

### CHAPTER OUTLINE:

- Introduction
- Vascular Imaging Techniques
- Arterial Disease**
  - / Arterial Compression Syndromes
- Venous Disease
- Vascular Tumours and Malformations
- Take-Home Messages
- References
- Test Your Knowledge

CHAPTER OUTLINE:

Introduction

Vascular Imaging  
Techniques

Arterial Disease

**Venous Disease**

Vascular Tumours  
and Malformations

Take-Home Messages

References

Test Your Knowledge

# / Venous Disease

# / Deep Vein Thrombosis (DVT)

Clots within the deep veins are more likely to produce a clinically significant PE because these clots are usually larger than those in the superficial system. Also, because they are surrounded by muscle, the chance of the clot being dislodged during muscle contraction is higher than for a clot in the superficial veins. For these reasons, the focus in a venous duplex examination is on the deep system.

Don't forget that thrombosis can also happen on the upper limbs and neck vessels.

Doppler US is a perfect tool for identifying and evaluating blood clots, thus allowing physicians to take actions to minimise the risks of clot embolisation and pulmonary embolism.



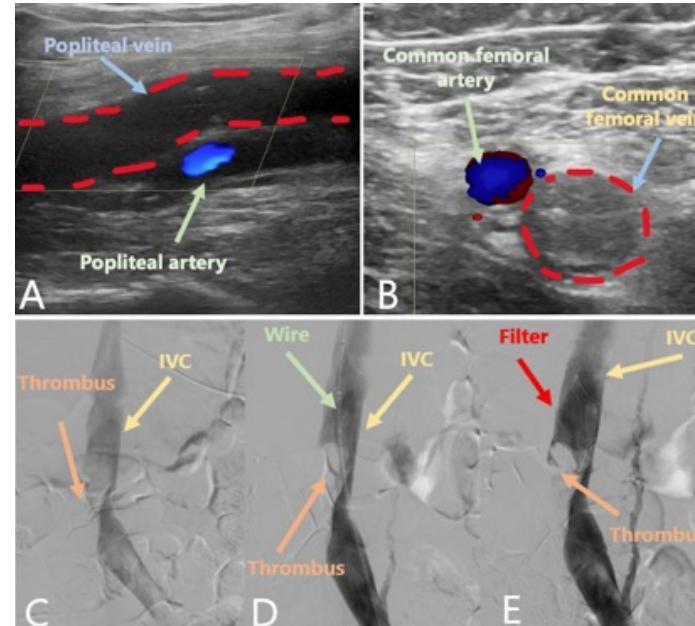

A and B: Doppler US of the thigh demonstrating occlusive thrombosis (highlighted in red) of the deep venous system of the left lower limb extending from the popliteal vein (A) to the left common femoral vein (B) and to the infra-renal inferior vena cava (IVC). Note only partly occlusive thrombus seen as a filling defect in C - arrow. This patient could not have anti-coagulation therapy, therefore an IVC filter was placed (D-E).

## / Vascular Imaging

### CHAPTER OUTLINE:

Introduction

Vascular Imaging Techniques

Arterial Disease

**Venous Disease**

/ Deep Vein Thrombosis

Vascular Tumours and Malformations

Take-Home Messages

References

Test Your Knowledge

### >< FURTHER KNOWLEDGE

Inferior Vena Cava Filter

<https://www.ncbi.nlm.nih.gov/books/NBK549900/>

# / Portal Hypertension (PH)

Portal Hypertension (PH) is defined as increased pressure in the portal venous system. A hepato-venous pressure gradient (HVPG)  $> 5$  mmHg or "in simpler terms" - a pressure gradient between one hepatic vein and the portal vein  $> 5$  mmHg makes the diagnosis.

This becomes clinically important when the pressure gradient rises to over 10 mmHg, due to the increased risk of complications.

The causes of PH can be divided according to their relationship to the hepatic sinusoids into:

- / **Pre-hepatic:** AV fistula, portal vein thrombosis
- / **Hepatic:** cirrhosis (**most common**), hepatitis
- / **Post-hepatic:** Budd-Chiari, congestive heart failure

Measuring the HVPG is an invasive task, and most of the time the diagnosis is made indirectly with surrogate markers of PH.

Duplex Doppler US, integrated with liver and spleen elastography represent the first line imaging method in suspected PH.



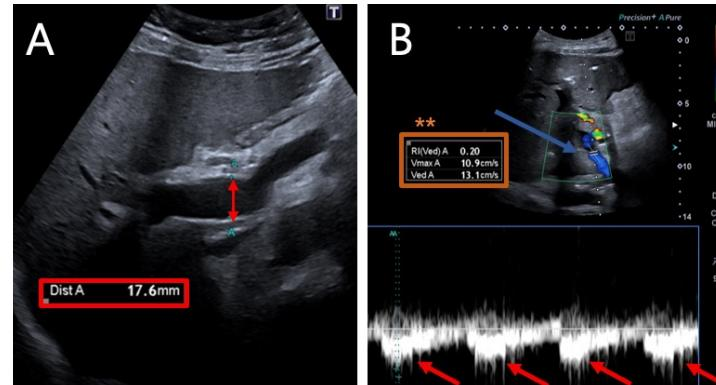

## <!> ATTENTION

Most common findings of PH include:

- / Portal vein dilatation ( $> 14$  mm) – image A
- / Splenomegaly ( $> 13$  cm bipolar length)
- / Ascites
- / Low portal venous velocity (Doppler)  $< 16$  cm/s (\*\*)
- / Porto-systemic shunts
- / Reversal/hepatofugal flow in the portal vein (late finding)

Image B – colour mode shows portal venous blood flow in blue, and the spectral waveform is displayed below the baseline – meaning blood is moving away from the probe, i.e., portal blood is moving away from the liver when it should normally move towards the liver hilum!

## Vascular Imaging

### CHAPTER OUTLINE:

- Introduction
- Vascular Imaging Techniques
- Arterial Disease
- Venous Disease**
  - / Portal Hypertension
- Vascular Tumours and Malformations
- Take-Home Messages
- References
- Test Your Knowledge

When the HVPG is above 10 mmHg, the pressure in the portal venous system (PVS) is so high that spontaneous porto-systemic collaterals begin to appear. These porto-systemic shunts or varices are connections between the portal venous system and the systemic circulation, allowing splanchnic blood to bypass the liver.

Most common varices include:

- / Oesophageal and paraesophageal varices
- / Left gastric varices
- / Retro-gastric
- / Paraumbilical vein recanalisation (so-called *Caput Medusae*)
- / Superior rectal vein (haemorrhoids)
- / Spleno-renal shunts

While these connections help alleviate the pressure in the PVS, they bring dire consequences to the patient:

- / **Risk of rupture and massive bleeding**
- / Hepatic encephalopathy
- / Hepato-renal syndrome
- / Hepatopulmonary syndrome



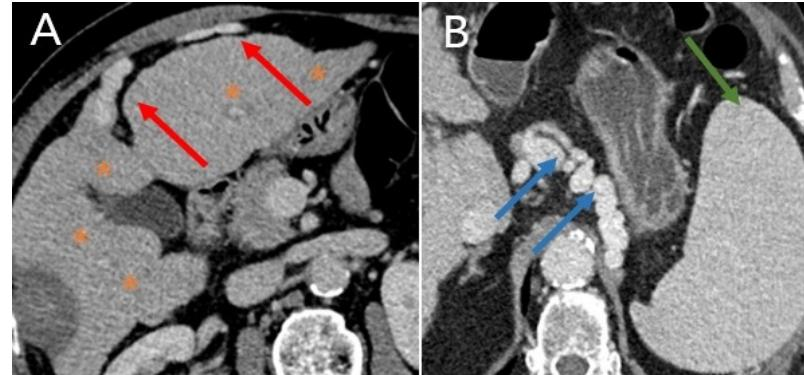

Axial contrast-enhanced CT slice of the portal phase (A) demonstrating an irregular and heterogeneous liver (cirrhotic, \*) with recanalisation of the paraumbilical vein (arrows). Axial contrast-enhanced CT slice of the portal phase (B) in another patient showing an increased spleen size (splenomegaly, arrow) and an abnormally engorged and tortuous varicose left gastric vein (arrow).

## Vascular Imaging

### CHAPTER OUTLINE:

- Introduction
- Vascular Imaging Techniques
- Arterial Disease
- Venous Disease**
  - / Portal Hypertension
- Vascular Tumours and Malformations
- Take-Home Messages
- References
- Test Your Knowledge

# Budd-Chiari Syndrome (BCS)

Budd-Chiari syndrome (BCS) is a potentially life-threatening disorder characterised by occlusion of the hepatic outflow tract usually at the level of the hepatic veins or the inferior vena cava.

Most common causes include hypercoagulable conditions and myeloproliferative diseases resulting in thrombosis of at least two hepatic veins.

The classic acute presentation is the triad of ascites, abdominal pain and hepatomegaly.

While US is usually sufficient for confirming the diagnosis, CT and/or MRI is often necessary for planning further treatment. Imaging features depend on the extent and duration of the disease.

A and B: Axial contrast-enhanced CT (portal phase) demonstrating no apparent hepatic veins entering the IVC, associated with a very heterogeneous liver showing different contrast enhancement between the peripheral and central liver parenchyma

Most common findings include:

- / No identifiable hepatic veins
- / Hepatosplenomegaly
- / Early enhancement of the caudate lobe
- / “Flip-flop appearance”- i.e., delayed enhancement of the peripheral liver with a more hypodense central parenchyma



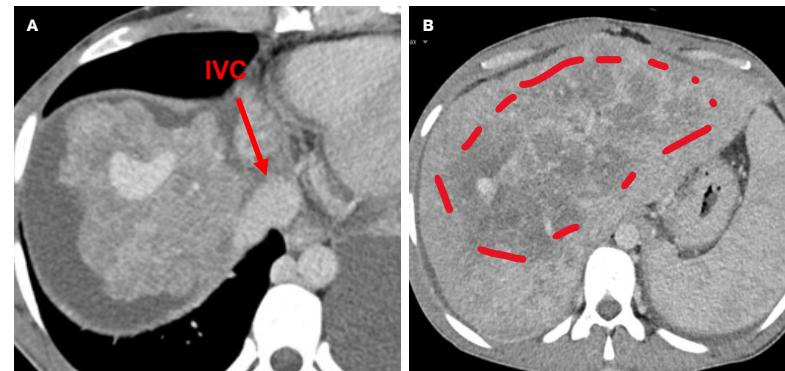

## Vascular Imaging

### CHAPTER OUTLINE:

Introduction

Vascular Imaging Techniques

Arterial Disease

#### Venous Disease

/ Budd-Chiari Syndrome

Vascular Tumours and Malformations

Take-Home Messages

References

Test Your Knowledge

Whilst anticoagulation is the cornerstone of treatment, most patients will need additional (more invasive) treatment like hepatic vein stenting, Transhepatic Intrahepatic Portosystemic Shunt (TIPS) or liver transplantation due to PH.

#### ATTENTION

In cases of severe PH with refractory variceal bleeding, hepatorenal syndrome or hepatic vein occlusion, an interventional radiologist can perform a TIPS procedure. This involves the creation of a “bridge” between a branch of a portal vein and one the hepatic veins (usually the right one) allowing for the splanchnic blood to bypass the liver and therefore reduce PH to “safer” levels.



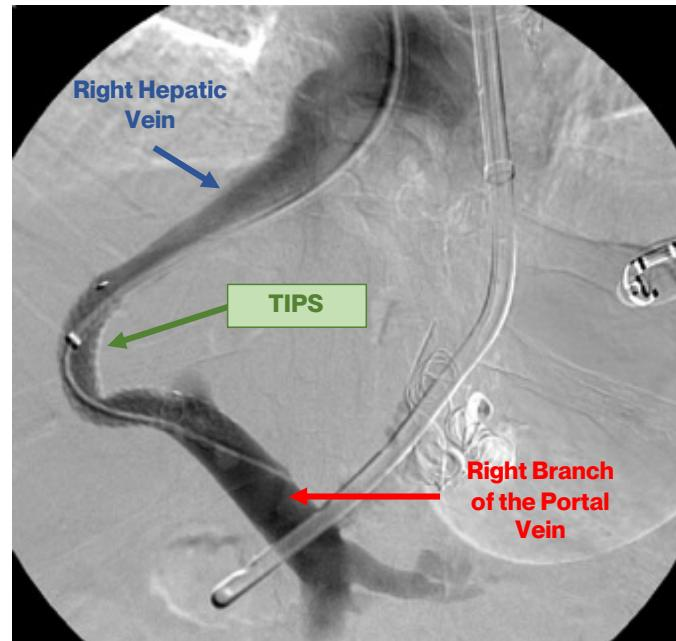

DSA demonstrating a stent creating a connection between the right branch of the portal Vein (red arrow) and the right hepatic vein (blue arrow) – TIPS (green arrow).

## Vascular Imaging

### CHAPTER OUTLINE:

Introduction

Vascular Imaging Techniques

Arterial Disease

**Venous Disease**

/ Budd-Chiari Syndrome

Vascular Tumours and Malformations

Take-Home Messages

References

Test Your Knowledge

# / Venous Compression Syndromes

Venous compression syndromes include:

- / May-Thurner syndrome (compression of the left common iliac vein, see below)
- / Nutcracker syndrome (compression of the left renal vein by the superior mesenteric artery)
- / Posterior nutcracker syndrome (trapping of the retro-aortic left renal vein between the aorta and vertebral column)
- / Paget Schröetter syndrome («effort thrombosis» due to subclavian vein compression in the costoclavicular space)



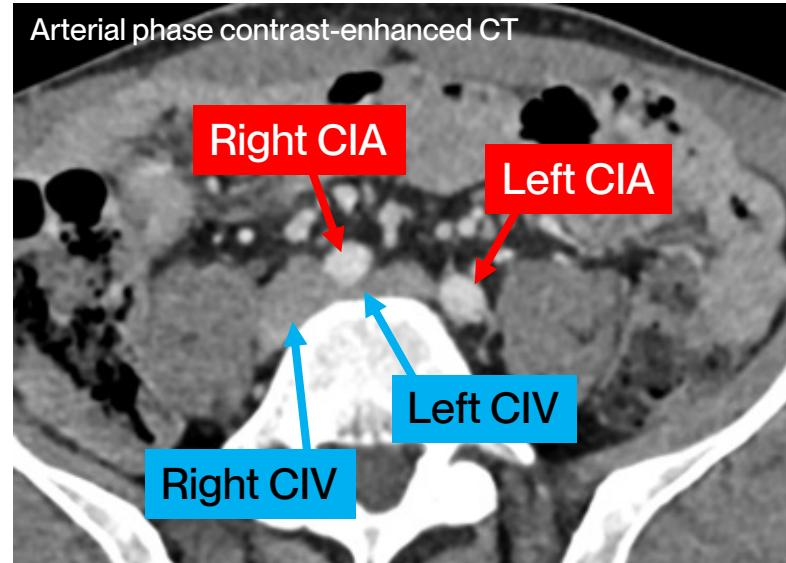

## >< FURTHER KNOWLEDGE

The May-Thurner syndrome is characterised by chronic compression of the left common iliac vein (CIV) against the lumbar vertebrae by the overlying right common iliac artery (CIA), with or without deep venous thrombosis. Compression of the left CIV is more common than compression of the right CIV as the former has a more transverse course. Pregnancy or long immobilisation are predisposing factors.

# / Vascular Imaging

## CHAPTER OUTLINE:

- Introduction
- Vascular Imaging Techniques
- Arterial Disease
- Venous Disease**
  - / Venous Compression Syndromes
- Vascular Tumours and Malformations
- Take-Home Messages
- References
- Test Your Knowledge

## / **Vascular Imaging**

### CHAPTER OUTLINE:

Introduction

Vascular Imaging Techniques

Arterial Disease

Venous Disease

### **Vascular Tumours and Malformations**

Take-Home Messages

References

Test Your Knowledge

# Vascular Tumours and Malformations

# / Definitions and Classification

Based on improved diagnostic and genetic features, according to the **International Society for the Study of Vascular Anomalies (ISSVA)**, vascular anomalies are divided into vascular tumours and vascular malformations.

**Vascular tumours** are neoplastic lesions, which can regress spontaneously (e.g., infantile haemangioma). They show increased proliferation of endothelial and vascular cells. Vascular tumours are classified into:

- / Benign tumours
- / Locally aggressive or low metastatic risk intermediate malignant tumours and
- / Malignant tumours

## ATTENTION

Use of the contemporary nomenclature is important to ensure appropriate management of vascular anomalies.

Therefore, the term “lymphatic malformation” should be used instead of the older terms “lymphangioma” or “cystic hygroma”. Likewise, the term “venous malformation” should be used instead of “cavernous haemangioma”.

US, CT and MRI play an essential role for the diagnosis of vascular tumours and malformations and are, therefore, pivotal for patient management.

**Vascular malformations** are non-neoplastic structural anomalies. They can be subdivided into:

- / Simple malformations > capillary, venous, lymphatic, arteriovenous malformations (AVMs) and arteriovenous fistulae (AVF) versus combined malformations > having > than one vascular component, e.g., lymphatic and venous
- / High-flow malformations > with an arterial component, e.g., AVMs, AVF versus low-flow malformations > without an arterial component, e.g., capillary, venous or lymphatic
- / Channel type malformations = malformations of major vessels
- / Malformations associated with syndromes, e.g., syndromes with venous malformations (Sturge-Weber, Klippel-Trenaunay, Proteus, blue rubber bleb naevus, Maffucci and Gorham-Stout) versus syndromes with high-flow malformations (Rendu-Osler-Weber, Cobb, Wyburn-Mason, Parkes Weber)

## / Vascular Imaging

### CHAPTER OUTLINE:

- Introduction
- Vascular Imaging Techniques
- Arterial Disease
- Venous Disease
- Vascular Tumours and Malformations**
  - / Definitions and Classification
- Take-Home Messages
- References
- Test Your Knowledge

# / Benign Vascular Tumours

**Benign vascular tumours** include pyogenic granuloma, haemangioma and Masson tumours. **Haemangiomas** can be divided into infantile and congenital forms. Infantile haemangiomas (absent at birth) usually have a triphasic growth: rapid initial proliferation, stabilisation and then regression until total involution.

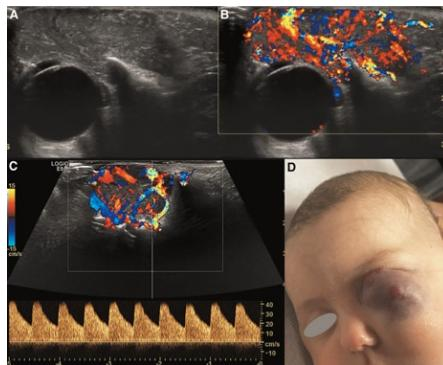

US of an infantile haemangioma (IH) of the left orbit in a 5-month-old boy, during the proliferative phase. B-mode US shows a hyperechoic mass with well-defined margins overlying the globe (A) and a very high vascular density at Colour-Doppler US (B). Spectral analysis revealed a low resistance arterial flow (C). The clinical appearance of the lesion is depicted in (D).

Both figures are reproduced from: Colafati GS, Piccirilli E, Marrazzo A, Carboni A, Diociaiuti A, El Hachem M, Esposito F, Zama M, Rollo M, Gandolfo C, Tomà P. Vascular lesions of the paediatric orbit: A radiological walkthrough. *Front Pediatr*. 2022 Nov 30;10:734286. doi: 10.3389/fped.2022.734286. PMID: 36533238; PMCID: PMC9748295.

## >< FURTHER KNOWLEDGE

At Doppler-US, the tumours are hypervascular. At MRI, haemangiomas in the proliferation phase are strongly hyperintense on T2, they show flow-voids and display major enhancement after iv. contrast administration. Involuting haemangiomas have a fibro-fatty aspect (high T1 signal) and they display decreased enhancement.



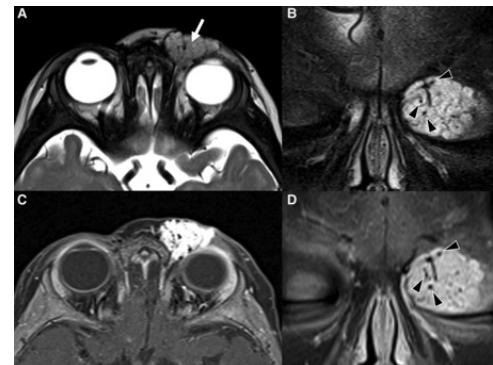

MR images of a left periorbital IH in a 1-year-old girl. Axial (A) and coronal fat-saturated (B) T2 weighted images show a well-defined hyperintense mass (arrow in A) with multiple internal flow voids (black arrowheads in B and D), extending from the anterior periorbital soft tissues into the orbit. Axial (C) and coronal (D) contrast-enhanced fat-saturated T1 weighted images show vivid homogeneous contrast enhancement of the vascular lesion.

## / Vascular Imaging

### CHAPTER OUTLINE:

Introduction

Vascular Imaging Techniques

Arterial Disease

Venous Disease

### Vascular Tumours and Malformations

/ Benign Vascular Tumours

Take-Home Messages

References

Test Your Knowledge

# / Locally Aggressive Vascular Tumours

Locally aggressive vascular tumours include **kaposiform haemangioendothelioma** and **Kaposi sarcoma (KS)**.

KS arises from lymphatic endothelial cells. There are **four types of KS**: classic, post-organ transplant, AIDS-related and endemic (in Africa). Infection with

the Human Herpes type 8 virus plays a major role in the aetiology of KS. The most common involvement in KS is subcutaneous and mucosal but deep organ involvement can also occur, e.g., the lungs. At CT and MR imaging, KS typically manifests with **strongly enhancing widespread cutaneous, subcutaneous and mucosal lesions**.



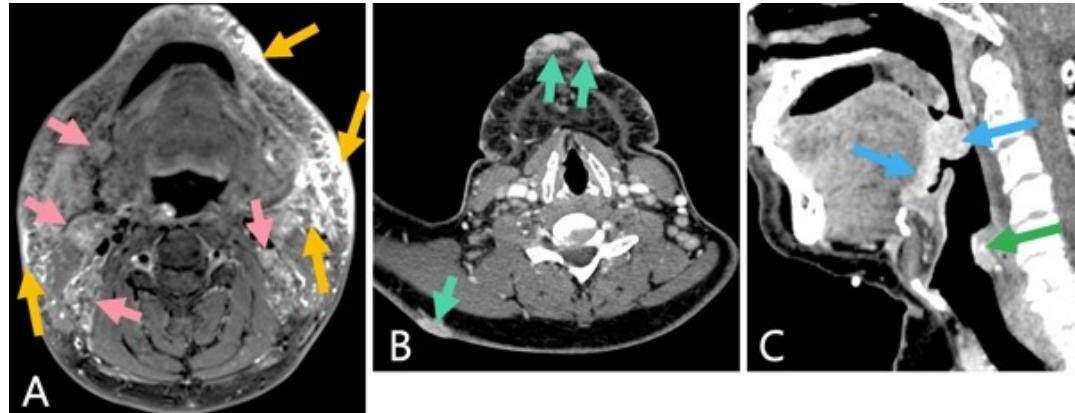

## >< FURTHER KNOWLEDGE

Characteristic MRI (A) and CT appearance (B and C) of KS in three different patients. Note widespread cutaneous and subcutaneous enhancement (yellow arrows) on the fat saturated contrast-enhanced T1, as well as enlarged enhancing lymph nodes (pink arrows), enhancing cutaneous nodules (turquoise arrows) at contrast-enhanced CT and nodular strongly enhancing mucosal masses involving the base of the tongue (blue arrows) and the posterior larynx (green arrow).

## / Vascular Imaging

### CHAPTER OUTLINE:

Introduction

Vascular Imaging Techniques

Arterial Disease

Venous Disease

### Vascular Tumours and Malformations

/ Locally Aggressive Vascular Tumours

Take-Home Messages

References

Test Your Knowledge

# / Malignant Vascular Tumours

Malignant vascular tumours include epithelioid haemangioendothelioma and angiosarcoma.

Angiosarcomas arise from vascular endothelial cells. Risk factors include lymphoedema, radiation therapy, exposure to toxic substances (e.g., vinyl chloride) and

genetic predisposition (e.g., neurofibromatosis type I).

Prognosis is poor. Angiosarcoma often involves the skin and subcutaneous vessels of the scalp. It can also involve the aorta and pulmonary arteries, the heart, chest wall and breast. Extravascular extension and metastases are common. Angiosarcomas are FDG avid.

## >< FURTHER KNOWLEDGE

Characteristic MRI (A and B) appearance of an angiosarcoma of the scalp. Note infiltrative cutaneous, subcutaneous and galea enhancement extending to the periosteum of the frontal bone on the fat saturated contrast-enhanced coronal and axial T1-weighted images (A and B). At histology, the tumour invaded the galea aponeurotica and the periosteum of the frontal bone.



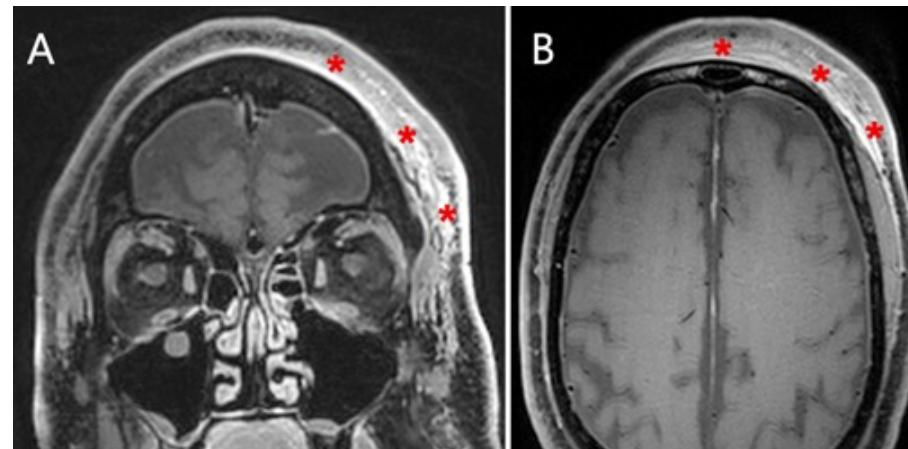

## / Vascular Imaging

### CHAPTER OUTLINE:

Introduction

Vascular Imaging Techniques

Arterial Disease

Venous Disease

### Vascular Tumours and Malformations

/ Malignant Vascular Tumours

Take-Home Messages

References

Test Your Knowledge

# / Vascular Malformations

Venous malformations are the **most common vascular** anomalies. They usually present early in life and do not regress spontaneously. Most often, they involve multiple anatomic spaces and they are heterogeneous at imaging.

## >< FURTHER KNOWLEDGE

Characteristic imaging features include:

- / US => venous flow or no flow
- / Phleboliths (which can be seen at US, CT and MRI) in about 40% of cases
- / MRI: high T2 signal and **absent** flow voids (as opposed to haemangiomas)
- / Contrast enhancement: variable
- / Contrast-enhanced **dynamic time-resolved MRA**: no arterial enhancement but gradual, persistent and late enhancement



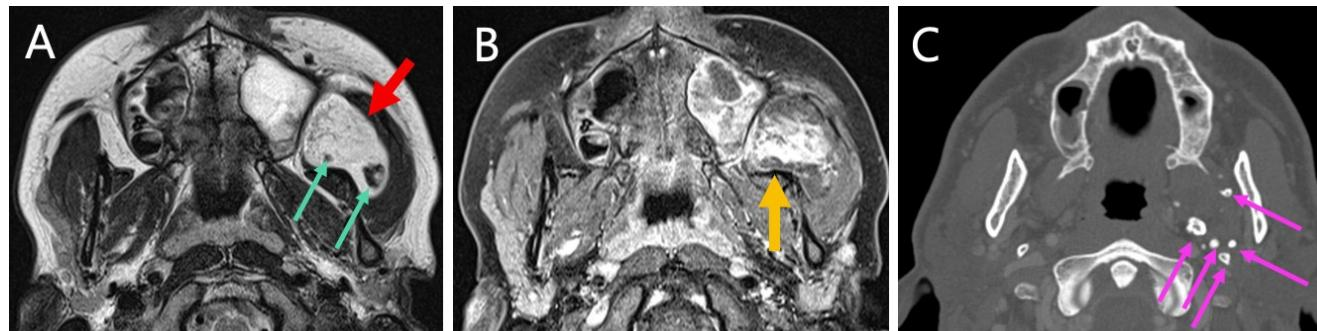

Axial T2-weighted (A) and contrast enhanced fat saturated T1-weighted (B) images show the typical features of a venous vascular malformation of the masseter muscle. Note high signal on T2 (A) and patchy contrast enhancement (B). Thin arrows point at phleboliths. CT image in another patient (C) with a venous vascular malformation of the parapharyngeal space shows the typical aspect of phleboliths (arrows).

## / Vascular Imaging

### CHAPTER OUTLINE:

Introduction

Vascular Imaging Techniques

Arterial Disease

Venous Disease

### Vascular Tumours and Malformations

/ Vascular Malformations

Take-Home Messages

References

Test Your Knowledge

High-flow vascular malformations include AVMs and AVF, which connect arteries and veins, bypassing the capillary bed.

- / **AVMs** - mostly congenital - have a dilated feeding artery, a nidus (tangle of vessels) and a dilated draining vein. They tend to increase in size over time.
- / In contrast, **AVF** are most often acquired (post-traumatic) and they do not have a nidus => i.e., there is a direct communication between a dilated artery and a vein.

#### >< FURTHER KNOWLEDGE

Sagittal T2-weighted (A) and contrast enhanced fat saturated T1-weighted (B) images show the typical features of a spinal AVM. Note flow voids (turquoise arrows) on T2 (A) and T1 (B) due to dilated feeding arteries and draining veins and no discernible soft-tissue component. MRA (coronal MIP image) in the same patient (C) shows the typical aspect of an AVM with a dilated vertebral artery (blue arrow) and dilated draining veins (gray arrows) and a nidus (pink arrows).

Images courtesy Maria Isabel Vargas, Geneva University Hospitals, Geneva University



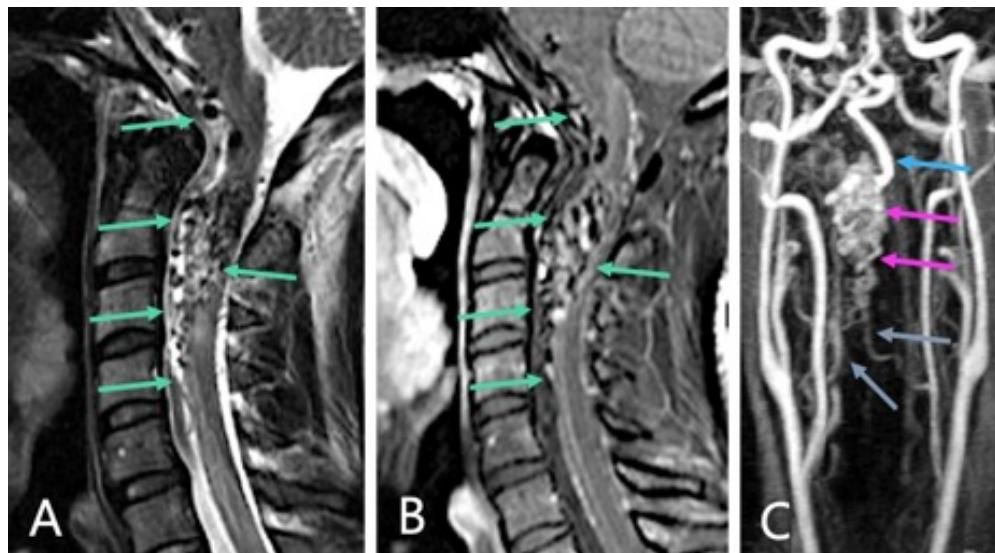

## Vascular Imaging

### CHAPTER OUTLINE:

Introduction

Vascular Imaging Techniques

Arterial Disease

Venous Disease

### Vascular Tumours and Malformations

/ Vascular Malformations

Take-Home Messages

References

Test Your Knowledge

**Lymphatic malformations** are low-flow malformations that most often present in childhood; they tend to involve multiple anatomic spaces and structures. They do not communicate with normal lymph vessels and are most often seen in the head and neck subcutaneously. Lymphatic malformations can cause osseous hypertrophy and can, therefore, lead to discrepancy in limb length. Lymphatic malformations

>< FURTHER KNOWLEDGE

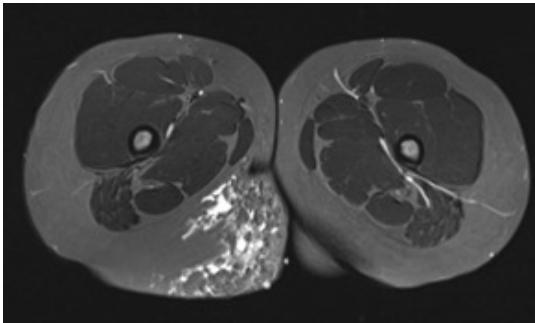

Lymphatic malformation of the right buttock. The subcutaneous lymphatic cysts, which are of high T2 signal, are of varying sizes and there is additional fat present between the cysts.

Image reproduced from: Gibson CR, Barnacle AM. Vascular anomalies: special considerations in children. CVIR Endovasc. 2020 Nov 22;3(1):60. doi: 10.1186/s42155-020-00153-y. PMID: 32886264; PMCID: PMC7474047.

can be macrocystic (= multiple large cysts) or they can be microcystic (= multiple tiny cysts).

Superficial lesions are diagnosed clinically whereas deep lesions require imaging for diagnosis. The **main complications** of lymphatic malformations are bleeding and infection.



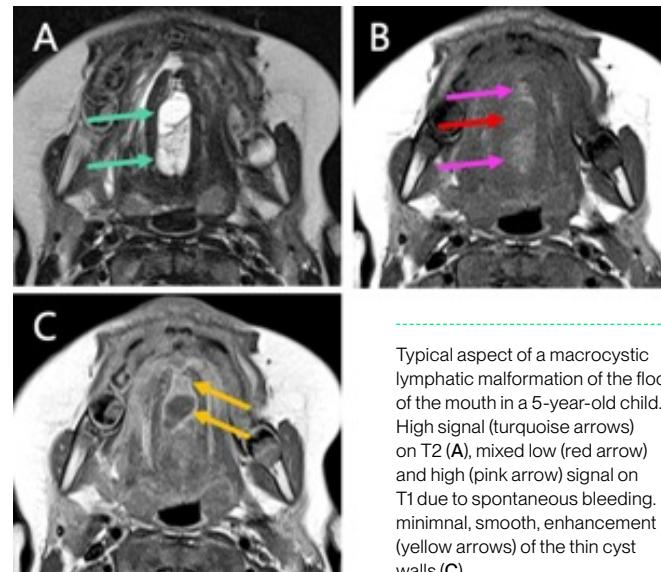

Typical aspect of a macrocystic lymphatic malformation of the floor of the mouth in a 5-year-old child. High signal (turquoise arrows) on T2 (A), mixed low (red arrow) and high (pink arrow) signal on T1 due to spontaneous bleeding, minimal, smooth, enhancement (yellow arrows) of the thin cyst walls (C).

## Vascular Imaging

### CHAPTER OUTLINE:

Introduction

Vascular Imaging Techniques

Arterial Disease

Venous Disease

### Vascular Tumours and Malformations

/ Vascular Malformations

Take-Home Messages

References

Test Your Knowledge

# / Take-Home Messages

- / Vascular imaging includes intraluminal, vessel wall and extraluminal space evaluation.
- / Blood vessels can be visualised with ultrasound, DSA, CTA and MRA, and each modality has advantages and disadvantages, including indications and contraindications to be taken in consideration.
- / Ultrasound is a good initial diagnostic tool to assess blood vessels, being readily available and having low costs.
- / CTA has a higher radiation dose than non-enhanced CT and uses iodinated contrast media. It has a high diagnostic accuracy in multiple vascular pathologies, e.g., atherosclerosis, arterial stenosis/occlusion, dissection, aneurysm, Budd-Chiari, PE, vascular compression, vascular tumours and many others.
- / MRA can be performed in any body part and can be used with or without contrast media. MRA is a very versatile non-invasive imaging technique allowing screening, evaluation and follow-up of a multitude of vascular pathologies, e.g., arterial aneurysms, AV malformations, arterial dissection, arterial stenosis, neurovascular conflicts, PAOD and many more.
- / During DSA not only diagnostic but also interventional radiologic therapeutic procedures can be performed.
- / Sometimes it is necessary to combine information from different vascular imaging modalities.
- / Distinction between vascular tumours and vascular malformations is essential and imaging plays an important role for diagnosis and treatment of these entities.

## / Vascular Imaging

### CHAPTER OUTLINE:

- Introduction
- Vascular Imaging Techniques
- Arterial Disease
- Venous Disease
- Vascular Tumours and Malformations
- Take-Home Messages**
- References
- Test Your Knowledge

# / References

- / Pellerito, J. S., & Polak, J. F. (2020). Introduction to vascular ultrasound (Seventh edition). Elsevier.
- / Doppler US of the Liver Made Simple, Dean Alexander McNaughton and Monzer M. Abu-Yousef, RadioGraphics 2011 31:1, 161-188 William Herring. Learning Radiology. (2023) ISBN: 9780323878173
- / John A. Kaufman, Michael J. Lee, Vascular and Interventional Radiology: The Requisites, 2nd Edition - August 19, 2013 eBook ISBN: 9780323076722
- / Liddy S, Mallia A, Collins CD, Killeen RP, Skehan S, Dodd JD, Subesinghe M, Murphy DJ. Vascular findings on FDG PET/CT. Br J Radiol. 2020 Sep 1;93(113):20200103. doi: 10.1259/bjr.20200103. Epub 2020 May 6. PMID: 32356457; PMCID: PMC7465845.
- / Joshua A. Beckman, Mark A. Creager, chapter 38 - Clinical Evaluation, Editor(s): Mark A. Creager, Victor J. Dzau, Joseph Loscalzo, Vascular Medicine, W.B. Saunders, 2006, Pages 560-569, ISBN 9780721602844
- / Le Page MA, Quint LE, Sonnad SS et al. Aortic dissection CT features that distinguish true lumen from false lumen - ajr. Available at: <https://www.ajronline.org/doi/full/10.2214/ajr.177.1.1770207> (Accessed: 07 December 2023).
- / Varennes L, Tahan F, Kastler A, Grand S, Thony F, Baguet JP, Detante O, Touzé E, Krainik A. Fibromuscular dysplasia: what the radiologist should know: a pictorial review. Insights Imaging. 2015 Jun;6(3):295-307. doi: 10.1007/s13244-015-0382-4. Epub 2015 Apr 30. PMID: 25926266; PMCID: PMC4444794.

- / Contemporary Management of Acute Pulmonary Embolism: Evolution of Catheter-based Therapy, Timothy A. Carlon, Daryl T. et all, RadioGraphics 2022 42:6, 1861-1880
- / Relevance of Spontaneous Portosystemic Shunts Detected with CT in Patients with Cirrhosis Silvia Nardelli, Oliviero Riggio et all, Radiology 2021 299:1, 133-140
- / Grus T, Lambert L, Grusová G, Banerjee R, Burgetová A. Budd-Chiari Syndrome. Prague Med Rep. 2017;118(2-3):69-80. doi: 10.14712/23362936.2017.6. PMID: 28922103.
- / Bansal V, Gupta P, Sinha S, Dhaka N, Kalra N, Vijayvergiya R, Dutta U, Kochhar R. Budd-Chiari syndrome: imaging review. Br J Radiol. 2018 Dec;91(1092):20180441. doi: 10.1259/bjr.20180441. Epub 2018 Jul 24. PMID: 30004805; PMCID: PMC6319835.
- / Morteza Naghavi. From Vulnerable Plaque to Vulnerable Patient. Circulation 108 (14): 1664-1672 DOI: (10.1161/01. CIR.0000087480.94275.97
- / Terashima M, Kaneda H, Suzuki T. Korean J Intern Med. 2012 Mar;27(1):1-12. (Accessed on 10 Apr 2023) doi: 10.3904/kjim.2012.27.1
- / Armando Ugo Cavallo. Circulation: Cardiovascular Imaging. Non-contrast Magnetic Resonance Angiography for the Diagnosis of Peripheral Vascular Disease, Volume: 12, Issue: 5, DOI: (10.1161/CIRCIMAGING.118.008844) <https://www.ahajournals.org/doi/10.1161/CIRCIMAGING.118.008844>
- / ISSVA Classification of Vascular Anomalies ©2018 International Society for the Study of Vascular Anomalies Available at "issva.org/classification" Accessed [January 14, 2024]
- / Gibson CR, Barnacle AM. Vascular anomalies: special considerations in children. CVIR Endovasc. 2020 Nov 22;3(1):60. doi: 10.1186/s42155-020-00153-y. PMID: 32886264; PMCID: PMC7474047.

## / Vascular Imaging

### CHAPTER OUTLINE:

Introduction

Vascular Imaging Techniques

Arterial Disease

Venous Disease

Vascular Tumours and Malformations

Take-Home Messages

References

Test Your Knowledge

## / **Vascular Imaging**

### **CHAPTER OUTLINE:**

Introduction

Vascular Imaging Techniques

Arterial Disease

Venous Disease

Vascular Tumours and Malformations

Take-Home Messages

References

**Test Your Knowledge**

# / Test Your Knowledge

# / Test Your Knowledge

<=?> QUESTION

1

## What are potential risks associated with DSA (several answers possible)?

- Allergic reaction
- Vessel damage from the catheter
- Infection at the site of catheter insertion
- Acute kidney injury

  **Vascular Imaging**

### CHAPTER OUTLINE:

- Introduction
- Vascular Imaging Techniques
- Arterial Disease
- Venous Disease
- Vascular Tumours and Malformations
- Take-Home Messages
- References

### Test Your Knowledge

# / Test Your Knowledge

<?> ANSWER

1

What are potential risks associated with DSA (several answers possible)?

- Allergic reaction
- Vessel damage from the catheter
- Infection at the site of catheter insertion
- Acute kidney injury

  **Vascular**  
Imaging

## CHAPTER OUTLINE:

- Introduction
- Vascular Imaging Techniques
- Arterial Disease
- Venous Disease
- Vascular Tumours and Malformations
- Take-Home Messages
- References

**Test Your Knowledge**

# / Test Your Knowledge

<?> QUESTION

2

## How is DSA of the renal artery usually performed (several answers possible)?

- A small incision is made in the skin and a catheter is inserted into the femoral artery
- Contrast media is injected into the bloodstream via the catheter
- Sequential X-ray images are acquired to visualise and document the blood vessels
- The procedure is always performed under general anaesthesia

  **Vascular Imaging**

### CHAPTER OUTLINE:

- Introduction
- Vascular Imaging Techniques
- Arterial Disease
- Venous Disease
- Vascular Tumours and Malformations
- Take-Home Messages
- References
- Test Your Knowledge**

# / Test Your Knowledge

<=?> ANSWER

2

## How is DSA of the renal artery usually performed (several answers possible)?

- A small incision is made in the skin and a catheter is inserted into the femoral artery
- Contrast media is injected into the bloodstream via the catheter
- Sequential X-ray images are acquired to visualise and document the blood vessels
- The procedure is always performed under general anaesthesia

  **Vascular Imaging**

### CHAPTER OUTLINE:

Introduction

Vascular Imaging Techniques

Arterial Disease

Venous Disease

Vascular Tumours and Malformations

Take-Home Messages

References

**Test Your Knowledge**

# / Test Your Knowledge

<?> QUESTION

3

To perform MR angiography, is it always necessary to inject contrast media?

- True
- False

  **Vascular**  
Imaging

## CHAPTER OUTLINE:

- Introduction
- Vascular Imaging Techniques
- Arterial Disease
- Venous Disease
- Vascular Tumours and Malformations
- Take-Home Messages
- References
- Test Your Knowledge**

# / Test Your Knowledge

<=?> ANSWER

3

To perform MR angiography, is it always necessary to inject contrast media?

- True
- False

  **Vascular**  
Imaging

## CHAPTER OUTLINE:

Introduction

Vascular Imaging  
Techniques

Arterial Disease

Venous Disease

Vascular Tumours  
and Malformations

Take-Home Messages

References

**Test Your Knowledge**

# / Test Your Knowledge

<?> QUESTION

4

To perform CT angiography, is it always necessary to inject contrast media?

- True
- False

  **Vascular**  
Imaging

## CHAPTER OUTLINE:

- Introduction
- Vascular Imaging Techniques
- Arterial Disease
- Venous Disease
- Vascular Tumours and Malformations
- Take-Home Messages
- References
- Test Your Knowledge**

# / Test Your Knowledge

<?> ANSWER

4

To perform CT angiography, is it always necessary to inject contrast media?

- True
- False

## Vascular Imaging

### CHAPTER OUTLINE:

- Introduction
- Vascular Imaging Techniques
- Arterial Disease
- Venous Disease
- Vascular Tumours and Malformations
- Take-Home Messages
- References
- Test Your Knowledge**

# / Test Your Knowledge

<?> QUESTION

5

How are blood velocity values at a site of a major arterial stenosis as compared to a normal artery?

- Decreased
- Increased
- Not changed
- Variable

  **Vascular**  
Imaging

## CHAPTER OUTLINE:

- Introduction
- Vascular Imaging Techniques
- Arterial Disease
- Venous Disease
- Vascular Tumours and Malformations
- Take-Home Messages
- References
- Test Your Knowledge**

# / Test Your Knowledge

<?> ANSWER

5

How are blood velocity values at a site of a major arterial stenosis as compared to a normal artery?

- Decreased
- Increased
- Not changed
- Variable

  **Vascular**  
Imaging

## CHAPTER OUTLINE:

- Introduction
- Vascular Imaging Techniques
- Arterial Disease
- Venous Disease
- Vascular Tumours and Malformations
- Take-Home Messages
- References
- Test Your Knowledge**

# / Test Your Knowledge

<?> QUESTION

6

What type of waveform can you see at Doppler-US after a major arterial stenosis?



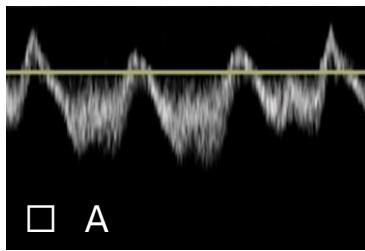

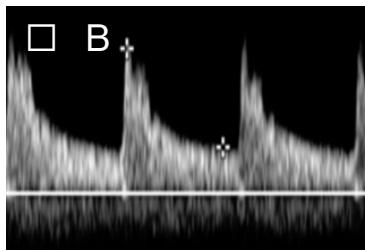

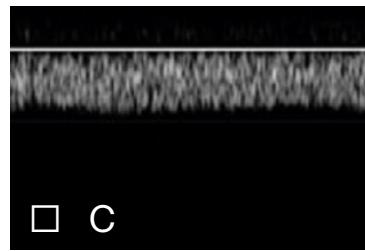

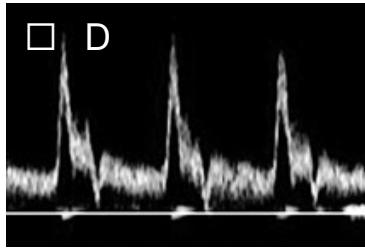

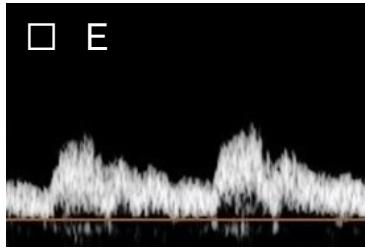

## Vascular Imaging

### CHAPTER OUTLINE:

Introduction

Vascular Imaging Techniques

Arterial Disease

Venous Disease

Vascular Tumours and Malformations

Take-Home Messages

References

**Test Your Knowledge**

# / Test Your Knowledge

<?> ANSWER

6

What type of waveform can you see at Doppler-US after a major arterial stenosis?



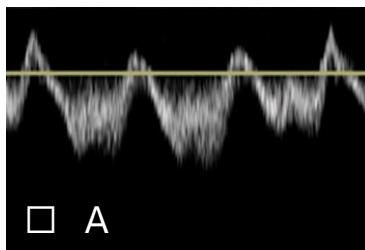

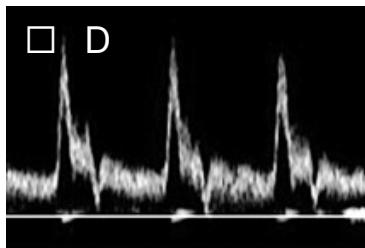

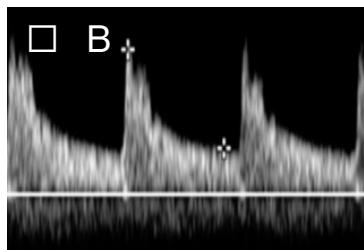

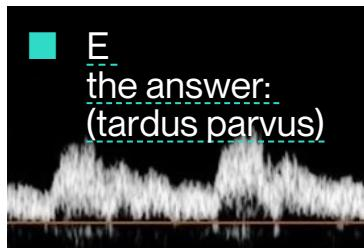

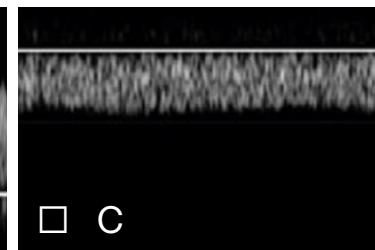

Vascular Imaging

## CHAPTER OUTLINE:

Introduction

Vascular Imaging Techniques

Arterial Disease

Venous Disease

Vascular Tumours and Malformations

Take-Home Messages

References

Test Your Knowledge

# / Test Your Knowledge

<?> QUESTION

7

What imaging features can you see in the false lumen of an aortic dissection compared to the true lumen (several answers are possible)?

- Larger than the true lumen
- Less enhancement than the true lumen
- Beak sign
- Surrounded by calcifications (if present)

  **Vascular Imaging**

## CHAPTER OUTLINE:

- Introduction
- Vascular Imaging Techniques
- Arterial Disease
- Venous Disease
- Vascular Tumours and Malformations
- Take-Home Messages
- References
- Test Your Knowledge**

# / Test Your Knowledge

<?> ANSWER

7

What imaging features can you see in the false lumen of an aortic dissection compared to the true lumen (several answers are possible)?

- Larger than the true lumen
- Less enhancement than the true lumen
- Beak sign
- Surrounded by calcifications (if present)

## Vascular Imaging

### CHAPTER OUTLINE:

- Introduction
- Vascular Imaging Techniques
- Arterial Disease
- Venous Disease
- Vascular Tumours and Malformations
- Take-Home Messages
- References
- Test Your Knowledge**

# / Test Your Knowledge

<?> QUESTION

8

What type of aortic dissection  
is this (see videos)?

- DeBakey I
- DeBakey III
- Stanford B
- Stanford A or  
DeBakey II



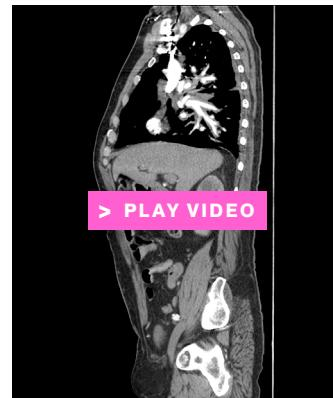

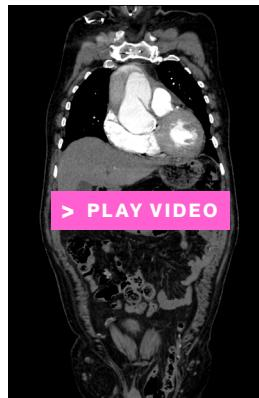

**Vascular Imaging**

## CHAPTER OUTLINE:

- Introduction
- Vascular Imaging Techniques
- Arterial Disease
- Venous Disease
- Vascular Tumours and Malformations
- Take-Home Messages
- References
- Test Your Knowledge**

# / Test Your Knowledge

<?> ANSWER

8

What type of aortic dissection is this (see videos)?

- DeBakey I
- Stanford B
- DeBakey III
- Stanford A or DeBakey II



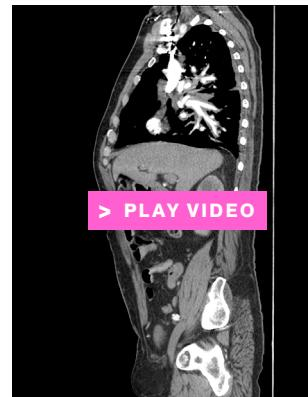

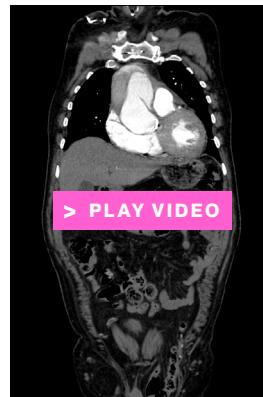

CTA of aorta (videos). Sagittal and coronal reconstructions showing Stanford type A dissection (DeBakey II) affecting the ascending aorta.

  **Vascular Imaging**

## CHAPTER OUTLINE:

- Introduction
- Vascular Imaging Techniques
- Arterial Disease
- Venous Disease
- Vascular Tumours and Malformations
- Take-Home Messages
- References
- Test Your Knowledge**

# / Test Your Knowledge

<?> QUESTION

9

Which statements regarding the CTA images below obtained in the emergency setting are correct?

- The arrow in A shows that the dissection involves the celiac trunk
- The arrowhead in B points at the true lumen
- The arrowhead in C shows that the left renal artery arises from the true lumen
- Image D shows perfusion impairment of the left kidney



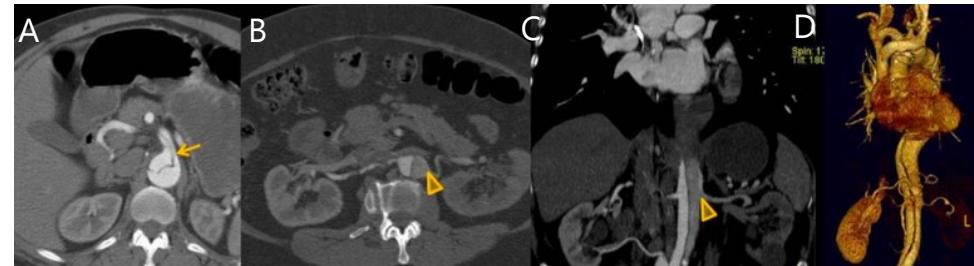

## Vascular Imaging

### CHAPTER OUTLINE:

Introduction

Vascular Imaging Techniques

Arterial Disease

Venous Disease

Vascular Tumours and Malformations

Take-Home Messages

References

Test Your Knowledge

# / Test Your Knowledge

<?> ANSWER

9

Which statements regarding the CTA images below obtained in the emergency setting are correct?

- The arrow in A shows that the dissection involves the celiac trunk
- The arrowhead in B points at the true lumen
- The arrowhead in C shows that the left renal artery arises from the true lumen
- Image D shows perfusion impairment of the left kidney



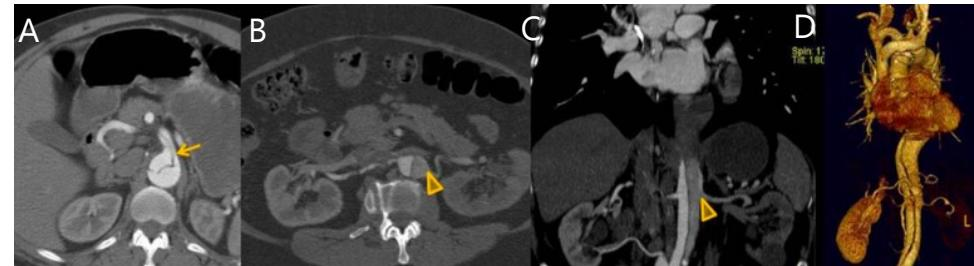

## Vascular Imaging

### CHAPTER OUTLINE:

Introduction

Vascular Imaging Techniques

Arterial Disease

Venous Disease

Vascular Tumours and Malformations

Take-Home Messages

References

Test Your Knowledge

# / Test Your Knowledge

<?> QUESTION

10

Which statements regarding the MR images below obtained in a 20-year-old patient are correct?

- The orbital lesion is strongly hyperintense on T2 and enhances substantially
- There are flow voids suggesting an AVM
- This is most likely a haemangioma
- This is most likely a low-flow venous malformation



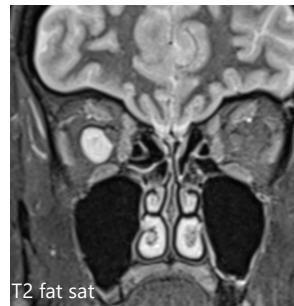

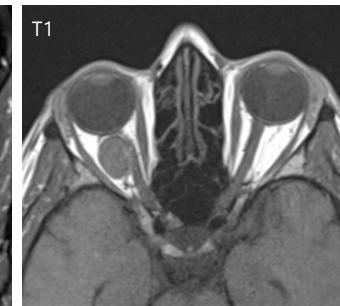

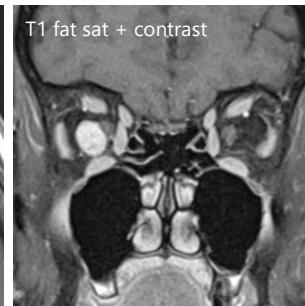

## Vascular Imaging

### CHAPTER OUTLINE:

Introduction

Vascular Imaging Techniques

Arterial Disease

Venous Disease

Vascular Tumours and Malformations

Take-Home Messages

References

**Test Your Knowledge**

# / Test Your Knowledge

<?> ANSWER

10

Which statements regarding the MR images below obtained in a 20-year-old patient are correct?

- The orbital lesion is strongly hyperintense on T2 and enhances substantially
- There are flow voids suggesting an AVM
- This is most likely a haemangioma
- This is most likely a low-flow venous malformation

<!> ATTENTION

DO NOT use the term haemangioma which is a neoplastic lesion! See ISSVA classification to avoid confusion!



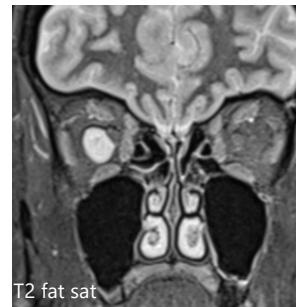

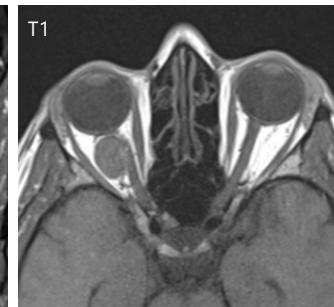

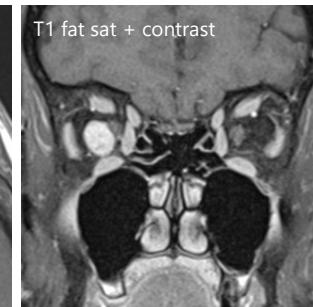

## Vascular Imaging

### CHAPTER OUTLINE:

Introduction

Vascular Imaging Techniques

Arterial Disease

Venous Disease

Vascular Tumours and Malformations

Take-Home Messages

References

Test Your Knowledge

